

THE "NEURILITY" OF THE KIDNEY

A MONOGRAPH ON NERVE SUPPLY TO THE KIDNEY

by

C. G. DE MUYLDER, M.D.

BLACKWELL
SCIENTIFIC PUBLICATIONS
OXFORD

*This book is copyright. It may not be reproduced in whole or in part without permission.
Application with regard to copyright should be addressed to the publishers.*

*Published simultaneously in the United States by
Charles C. Thomas, Publisher, 301-327 East Lawrence Avenue, Springfield, Illinois*

*Published simultaneously in Canada by
The Ryerson Press, Queen Street West, Toronto, 2*

First published March, 1932

TO MY WIFE
C D

FOREWORD

The application of modern methods of investigation to the study of renal function in normal and pathological conditions has elucidated a number of problems which were not well understood a few years ago, in particular the development of biochemical techniques has helped to advance the interpretation of kidney function in a way which would otherwise be lacking. With the clearance methods the three assumed stages of urine formation, i.e. filtration, reabsorption and secretion, have been carefully analysed although there is still an ample field open to speculation. From these biochemical studies and from other fields of approach one thing appears to be certain, namely that the kidney has an almost unique capacity to adapt itself to the requirements of the body as a whole, an exquisite adaptability which cannot be readily understood without accepting an equally rich innervation of this organ.

The sensitivity of the kidney to nervous stimulation was an early finding of Claude Bernard which Vulpian confirmed and which has repeatedly been demonstrated. But the finding that the denervated kidney also shows a certain capacity for adaptation, even if more limited or altered from the normal, seems to indicate that the kidney possesses an autonomous innervation which can control kidney function independently from the higher centres. A large number of accurately observed facts indicate that the unique and characteristic behaviour of the kidney depends upon its nervous and vascular components. Some illustrative examples of this are:

1. In monkeys and cats it has been found that during pressor responses evoked by electrical stimulation of some parts of the cerebral cortex the limb volume usually increased while the kidney volume diminished. The intra-arterial injection of Indian ink during such experiments shows the virtual exclusion of the ink from the vascular bed of the renal cortex.
2. Haemorrhage in frogs and rabbits and asphyxia in frogs causes a marked constriction of renal cortical vessels but if a splanchnicectomy is previously performed such a constricting effect is always markedly decreased when not totally prevented.
3. Intra-arterial injection of a low concentration of phenol urethane which does not cause vasoconstriction in the legs does constrict the renal arteries.
4. Bilateral renal cortical necrosis in human pathology is a measure of the damage that may follow alterations of blood flow within the kidneys. This alteration is probably due to a spasm of the cortical arterioles.

Even the interpretation of findings of the clearance method needs to assume an independent and exquisitely fine response of small segments of the intrarenal arterial tree such as the afferent and efferent arterioles of the glomerulus.

It is a fact that the profuse literature on the investigation of renal function

by "clearance" methods has not been paralleled by comparable work on the detailed neuro-vascular architecture of the kidney, and in this sense this book by Dr De Muylder is a welcome contribution to the understanding of such minute intrarenal arrangements. His personal work, both in America and in Belgium, has permitted him to incorporate into his methods that which he has found beneficial in both these schools. As a Belgian it is not only natural but indeed satisfactory, that he brings into his monograph a wealth of information from the school to which he belongs, and in several instances his personal contributions serve to integrate previous work by some of his colleagues. More than this, he brings forward data which, up to now, have not been sufficiently appreciated. For instance, that neither the nerves of the *metanephric blastema* nor those of the *ureteral bud* innervate the *medulla propria* and he insists that the nephron must be considered as a neuro-vasculo-tubular unit. He dismisses the existence of secretory nerves, pays due attention to the innervation of the intrarenal veins and suspects that the area between cortex and medulla (the *juxta-medullary region*) has a sensory nerve supply and that nerve endings may be found in the veins of the kidney, resembling the *presso-receptors* of the large veins of the cardio-pulmonary area.

On several points De Muylder's work is a challenge to accepted traditional views, but when findings give way to speculation this is not brought forward to claim new knowledge but to fill existing gaps until new data removes or confirms what he has tentatively put forward.

Having been personally engaged in an investigation of the role of the nervous and vascular systems in the conditioning of kidney function I am acquainted with the enormous difficulties of integrating data from fields so widely apart as those of *biochemistry*, *radiology*, *histology*, *physiology*, *pathology* and *clinical medicine*. Four years ago, with some colleagues, I published the findings of the different behaviour and, not infrequently, opposite response of many of the *renal cortical vessels* to those of the *renal medulla*, a finding which has been repeatedly observed in our experiments with rabbits and which has also been confirmed by a substantial number of other investigators working both with rabbits and with other species, including monkeys. Some workers, however, claim they have been unable to confirm our observations and the facts are still under scrutiny. If such an observation, which has been readily repeated and can be visually recorded, has not been confirmed by other research workers, it is not surprising that the integration of so much more complex and frequently conflicting data takes such a long time and sustained effort. Dr De Muylder's contribution will help to increase our knowledge and to focus the attention of many observers on the role of the nervous system in controlling the blood flow through the different components of the nephron.

PREFACE

ABOUT fourteen years ago, when we began a study of the nerve supply to the kidney, we did not fully realize the manifold possibilities of the subject, its intimate relationship to some pathological problems became obvious to us only

We decided therefore to review available published data and to initiate a new examination of the anatomy of the renal nerves. We soon became aware that the argument mainly revolved about the microscopic anatomy of the intrarenal nerves, and we have concentrated on this subject. Our line of approach to this problem may be summarized as follows: first, we decided to use a technique for staining the visceral nervous system which would not be vulnerable to basic criticism at the present state of our knowledge, second, because the nerves in the adult kidney form very intricate plexuses, we chose to study them during development from early embryonic to adult stages, so that we could witness the constitution of the more elaborate picture displayed by the adult. This policy proved to be a very gratifying one in various respects, the results of nervestaining are much more successful during early stages of life and we have been able to describe structures which have not previously been described.

During the course of these investigations, our attention was drawn to the juxtaglomerular apparatus. The significance of some of the components of this apparatus became clear as we came to understand how they reacted under nephrosclerotic conditions and how they might be linked to a special type of neoplastic degeneration. Comparative anatomy enabled us to understand various facts which would otherwise have remained obscure. Comprehensively, our knowledge of the innervation of the kidney appears to fit very closely the more recent advances in renal physiology and experimental pathology. We are acutely conscious of the fact that many important problems remain unsolved, but it seemed advisable to summarize our present data and to make a general survey of the subject available to those who are interested in the role of the nervous system in the functioning of the kidney.

ACKNOWLEDGEMENTS

We wish to express our gratitude to those who helped us in the preparation of this monograph to Professor E VAN CAMPENHOUT without whose advice and criticism this work would never have been done, to Professor P LACROIX for his encouragement and for many photomicrographs, to Professor D H BARRON who enabled us to study a series of sheep embryos, while being at the University of CAMBRIDGE to the department of Gynecology and Obstetrics of the University of LOUVAIN (Prof R & J A SCHOCKAERT) for kindly allowing us to use some of their embryonic material to the department of Surgery A of the University of LOUVAIN (Prof G DEBAISIEUX) for the opportunity to study surgical specimens, to Mr G WIJNS of the University of BRUSSELS for the photomicrographs, to Mrs GEREBTZOFF, Miss PIOTTI and Mr BRULLEMANS who made our drawings and diagrams, to Dr R E LIVINGSTON for reviewing part of the manuscript, to Professor P GERARD and Professor A POLICARD for their permission to reproduce illustrations already published in the 'Archives de Biologie' and in the 'Bulletin d'Histologie appliquee' respectively, to all those who helped us to carry on our work, were it but by not interfering with it

CII DE MUYLDER

TABLE OF CONTENTS

	PAGE
FOREWORD BY PROF J TRUETA	V
PREFACE	VII
ACKNOWLEDGEMENTS	IX
TABLE OF CONTENTS	XI
LIST OF ILLUSTRATIONS	XIII

CHAPTER I

Normal innervation of the kidney

A Technical remarks	I
B Position of the problem	4
C Microscopical data	12

CHAPTER II

<i>The normal juxtaglomerular apparatus</i>	35
---	----

CHAPTER III

Comparative anatomy

A Alligator lucius	42
B Other vertebrates	44

CHAPTER IV

Possible relationship between nervous elements and some aspects of renal pathology

A Nephrosclerosis	50
B The renal nerves in nephrosclerosis	51
C The juxtaglomerular complex in nephrosclerosis	51
1 The second convoluted tubele	52
■ The muscle cells of the juxtaglomerular arterioles	56
D Neoplastic processes in the kidney and neurogenesis	60

CHAPTER V

<i>Significance of the nervous constituent of the kidney</i>	68
--	----

BIBLIOGRAPHY	75
--------------	----



LIST OF ILLUSTRATIONS

[illegible]

	PAGE
34 Photomicrograph of iron containing cells in the kidney of the turtle	45
35 Photomicrograph of iron staining granules in paraganglionic cells in the renal hilum of a rooster	45
36 Photomicrograph of nerve cell in the kidney of the carp	46
37 Photomicrograph of modified muscle cells in the wall of an abdominal artery of the carp	47
38 Drawing of a free tubular segment in human nephrosclerosis	51
39 Photomicrograph of a medullated nerve fiber in a human atrophic kidney to show GOLGI's funnels	52
40 Photomicrograph of macula densa and glomerular hilum in spontaneous nephritis of the adult rabbit	55
41 Photomicrograph of macula densa and so called pseudo MEISSNERIAN corpuscle in the kidney of a dog	56
42 A & B Low and high magnification photomicrographs of vascular root of glomerulus to show micromuscular sphincter (human kidney)	57
43 Diagram of the juxtaglomerular complex	60
44 Photomicrograph of paraganglionic cells in a human semilunar ganglion	63
45 Semi diagrammatic drawing of relationship between intravenous nerve endings and periarterial plexuses	68
46 Diagram of the changes observed in periarterial myocytes in Alligator and Mouse	69

THE NERVE SUPPLY TO THE KIDNEY

CHAPTER I

Normal innervation of the kidney

A TECHNICAL REMARKS

THE microscopical innervation of the kidney in various species of mammals (mouse, rat, guinea pig, cat, dog, etc. including man) appears to be remarkably constant, when examined by the same method, CAJAL's reduced silver technique, the specificity of which is well-known.

Recently, though, there has been some argument about the type of nerve fibers actually stained. NOVIÐEZ (1939, ¹⁴⁴), NOVIÐEZ & HARE (1942, ¹⁴⁵) and WRETE (1950, ¹⁰⁷) have claimed that the orthosympathetic postganglionic fibers remain unstained or take a light-brown colour. RANSON and BILLINGSLEY (1918, ⁶¹) had already expressed similar views. WEBER (1940, ¹⁰³), BAUMANN (1941, ⁶), ELFTMAN (1943, ⁶), UNGEWITTER (1943, ¹⁰⁹), HARMAN and DAVIES (1948, ¹⁰²) have noticed significant differences between deep- and light-staining fibers, the deep-staining ones generally being of the

'sympathetic' type. It is difficult, however, to make a didactic statement because of the rather common observation of varying darkness of the black colour from the periphery to the center of the specimen submitted to silver impregnation. We agree that some fibers are darker than their neighbours, but we prefer to differentiate fibers by their structure, thickness and the degree of myelinization. Altogether, the various morphological characteristics, among which the quality of impregnation is the most obvious but not the most important, may have a special meaning (ortho or parasymphathetic fibers, pre- or post-ganglionic or cerebro-spinal fibers) and the observer is on more solid ground if he takes all of the characteristics of the fiber into account rather than rely upon the shade of brown or black to determine his classification.

The real nature of the morphological characteristics of the nerve fibers is not known. NAGEOTTE (1922, ³⁸) has published a reconstruction of a myelinated nerve fiber, which is classical, not unfrequently nerve fibers are seen showing various structures appearing in NAGEOTTE's general picture. The appearance of the sheath of myelin itself varies considerably the same is true

THE NERVE SUPPLY TO THE KIDNEY

of the nerve fiber, the axoplasm, the neurofibrils, and the so called MAUTHNER's sheath. We do not know to what extent the various aspects correspond to the structure of the living stage. Various works, by J. Z. YOUNG (1936,^{208 209}, 1937,²¹⁰) mainly, using giant axons from Cephalopods, Crustacea and Annelids threw some light on that problem. It may be suggested for the time being that if neurofibrils do not exist in the axoplasm, at least there is some inner longitudinal organization of the molecules, there must be an interphase between the semi-fluid axoplasm and the sheath of myelin, the fatty layer is sandwiched between the fiber proper and the SCHWANN cells, unmyelinated fibers seem to have a fatty layer obscured by the presence of proteins, a fatty layer may sometimes be present outside a fibrocytic layer, and so on. Other aspects are accounted for by a variety of pathological and experimental phenomena. For the purposes of this study we need not be concerned with all of the discrepancies between the nerves in vivo and on stained sections. We require only a technique without too many artefacts, and producing them consistently. Our experience confirms that CAJAL's reduced silver impregnation fits these requirements. This technique might not show all the finest nerve fibers but the fibers shown by the properly applied method are beyond any doubt nervous structures. As mentioned above, there is more than one test for establishing the nervous nature of a fiber or a cell, among these "marks" of "neurality" are the shape or contour, the internal structure, the affinity for various stains and the lack of affinity for others. Bearing this in mind at every stage of the researches, one should not label "nervous" every black or brown fiber encountered in a section — even if the tissue is supposed to be correctly impregnated by either one of the classical, or the modern, fashionable, silver-stains — without



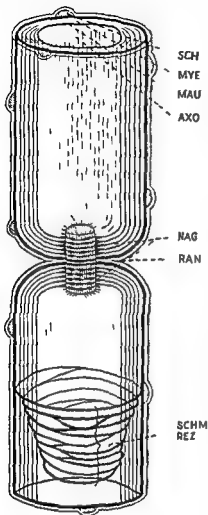

SCHM SCHMIDT LANTERMAN INCISURE
 REZ network of RIZZONICO inside funnel
 of GOLGI. The outer layers represented
 by the LENK LAIDLAW sheath, the mesh
 work of KEY and RETZIUS and epineurium
 are not pictured in this reconstruction.
 The network of neurokeratin is omitted
 too although it is sometimes very useful
 to ascertain the presence of myelin

NORMAL INNERVATION OF THE KIDNEY

3

first establishing the presence of typical SCHWANN-cells or their cytoplasmic syncytium, of myelin sheaths, of eventual MAUTHNER's sheaths, of axoplasma, axons and neurofibrils

We controlled our results by various other techniques, such as the ROGERS method (modification of BIELSCHOWSKY's silver-impregnation, for paraffine sections)¹, MASSON's trichrome (iron hematoxylin, ponceau of xylydin and acid



FIG. 2 Human semi-lunar ganglion after reduced silver impregnation this technique was used for the majority of our specimens and fits the requirements referred to in the text

fuchsin, anilin blue or light green) silver impregnation of reticulum (Foot), haemalun eosin, a s o

As the results of these different methods complemented each other, we were able to obtain an overall picture which we believe to be quite complete and comprehensive

Great care should also be exercised in correlating structure and function K. KURE, for instance, (1933, ²⁰) concluded from his observations on the splanchnic nerves that the fibers with a visible myelin sheath and which were thicker than five micra were of a gustative type (because they were never

¹ We are indebted for these controls to prof E. VAN CAMPENHOUT who applied ROGERS' method to some of our material

found in the splanchnic area and because such a sensitivity was absent in the same area) and that the fibers which had a caliber of three to five micra conveyed the sensations of pain. Having demonstrated both types of fibers in the renal area, KUBO (1935, ¹⁰) denied KURE's hypothesis, because there are no gustative impulses arising from the renal area, and no painful stimuli arising from the renal parenchyme (where the smaller fibers were seen).



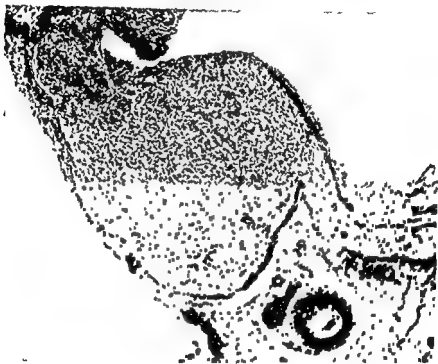

FIG. 3 Photomicrograph of a ganglion in the hilum of the kidney of a human newborn such ganglions are very frequent in this location. Masson's trichrome

Because the main difficulty to the examination of renal nerves has always been the proper staining of nervous structures, we felt that technical discussions which might be helpful should be included. This view will be supported by a short summary of the published data

II POSITION OF THE PROBLEM

Many communications have been devoted to the study of renal innervation. The majority of these are referred to in our previous publications and we mention here only the most important historical features. We give first a brief list of early textbooks where reference to renal innervation may be

found¹, but, as gross dissection of the renal hilum reveals the presence of many nerves and ganglions, we shall not make any particular mention of such descriptions, nor shall we discuss the significance of their variations

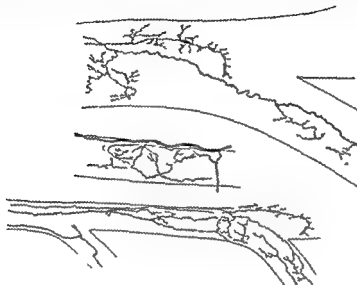

FIG. 4 Drawing of arterial nerve endings in the kidney according to VAN GEPUCHTEN Silver impregnation (GOLGI)

KOLLIKER V, *Handbuch der Gewebelehre des Menschen*, 1863—1867

Periarterial nerves are followed to interlobular arteries, no endings are demonstrated

LUDWIG, C, in STRICKER'S *Handbuch der Lehre von den Geweben des Menschen und der Thiere*

Periarterial plexuses with a few ganglions exist, but their endings are unknown

FREY H *Handbuch der Histologie und Histochemie des Menschen* 1874

The structure and function of intrarenal nerves are unknown

KRAUSE W *Allgemeine und microscopische Anatomie*, 1876

The renal nerves are probably exclusively vascular

TOLDT K *Lehrbuch der Gewebelehre*, 1877—1888

There are perivascular renal nerves but their endings are unknown

SCHAFER in QUAIN'S *Elements of Anatomy* vol 2, 1882

Renal nerves are small arise directly from the renal plexus and the small sympathetic nerve and contain fibers originating as well from the sympathetic as from the cerebrospinal system They are followed up along the fine arteries but their endings are still not known

VAN GEPUCHTEN A, *Anatomie du système nerveux de l'homme* 1892

See fig 4 and summary table below

This list is not exhaustive the descriptions are quoted mostly from RETZIUS (1892 '64) more references to early textbooks are mentioned in D EVANS'S contribution to this subject (1899 43)

THE NERVE SUPPLY TO THE KIDNEY

TABLE I

Name and Year	Material	Methods	Observations	
			1 Vessels and connective tissue	2 Nephron itself
PAPPENHEIM 1841	3 year old child 30 year old man		Nerves follow intrarenal arteries, they are demonstrated along arteries of 1 mm in diameter (or 3 mm) No ganglionic cells	
HOLBKROOK 1883	Pig, sheep ox, cat, man (child)	COHNHEIM LOWMYER (chloride of gold)	Many nerves, mainly non medullated in peritubular layers and bundles, they form the plexuses of the afferent vessels and reach the capillaries of the tuft, with nerve fibrils in the walls and between the smooth muscle cells Small number of true ganglia	Non medullated peritubular nerves give off peritubular plexuses on either side of membrana propria, with delicate fibrils in the cement between epithelial cells, anastomosing with intercellular spaces Exceedingly scanty non medullated nerves, apparently independent from arteries, in the pyramidal substance
REZNIUS 1892	Young mouse and rabbit (11 days)	GOLGI	Peritubular plexuses with knob like endings on smooth muscle cells, reaching vasa afferentia, ending where glomerulus begins (free endings around arteries and in vascular hilum of glomerulus) No ganglionic cells	No tubular nerves
VAN GEHLENGEN 1892 1897	Mouse and rat	GOLGI	Free ending twigs in walls of blood-vessels (See fig 4)	
BERKLEY 1893	(Dog), mouse	GOLGI (modified)	Peritubular non medullated plexuses (some fibers are extremely fine, some are quite coarse and broad), giving off short branches with end bulbs on smooth muscle cells, extending to Bowman's capsule in a meshwork surrounding the capsule without entering it and bearing round knob like endings No nerves connected with venous trunks nor on vasa recta Numerous ganglionic enlargements of the fibrils but no real nerve cells(?)	Arterial plexus gives off fibers to tubuli contorti wrapped in fibrils supplied with endings on and inside membrana propria Also fibers around and between collecting tubuli In purely medullary areas nerve fibers are very rarely met with

KOLLIKER 1893	Mouze (24 d old)	Golgi (fast)	Rich plexus along arteries up to Nephros corpuscle with endings upon corpuscle and fibers running around it to opposite pole to form a meshwork on efferent vessel and send branches between tubules branches also reach renal capsule where they show endings	No nerves on tubules themselves nor in the medullary proper
AZOULAY 1894	Man human fetus	Golgi	Plexus of non medullated varicose fibers unfrequently around vessels No definite nervous cells No interstitial nervous cells	Plexus mostly penetrating through medullary renal substance where a few fibers stay while others reach the cortex which exhibits many free narrow fibers with knob like endings on the wall of tubular cells or glomerular epithelium (probably not yet true endings)
AZOULAY 1895	2 day old guinea pig	Cajal (fast)	Strictly periaarterial nerves with knob like endings turning around glomeruli to renal lobules giving off 1 or 2 small branches to the vas afferens entering the glomerulus where they give 2 to 4 varicose branches to the inner aspect of Bowman's capsule and between the capillary loops send sensory branches regulating blood pressure through vasomotor nerves	No tubular nerves
Prinsal 1896	Rabbit guinea pig mouse	Golgi	Very rich periaarterial plexuses with endings on smooth muscle cells and varicosities forming a plexus around Bowman's capsule or more often sending fibers running around the capsule and ending afterwards endings on the capsule itself and very scarce fibers entering the tuft to end on capsular epithelium and capillary loops Ganglionic cells (?) and pseudo ganglionic cells belonging to connective stroma(?)	Arterial plexus gives off varicose fibers to tubules following membrana propria ending on it or between epithelial cells

NORMAL INNERVATION OF THE KIDNEY

9

Same results as SPANNER		Same results as SPANNER	
CHABADASHI 1927	Rana esculenta Rana temporaria Bufo vulgaris	Methylene-blue	Periarterial plexus mainly peria- arterial forming a pericapsular (Bow man's) net and extending to tubules Ganglia present
SPANNER 1928	Rana agilis and mostly Anguilla glis	Cajal (mod. fixed)	Periarterial nerves and plexuses (me- dullated and non medullated) with end bulbs in the vascular wall and many terminal branches on Bow man's capsule and fibers inside glo- merular tuft Vascular nerves are clearer than tubular nerves Oedema and atrophy of nerves in disease
WIMOTO 1928	Frog toad turtle pigeon cock duck mouse rat, guinea pig rabbit dog man	Methylene-blue (with critical re- marks)	Nervous vascular net giving intra- glomerular nerves through hilum and capsule without true visible endformation Non medullated nerves
HIRT 1930	Frog	Bielschowsky (modified) Ehrlich (with technical re- marks)	Non medullated periarterial plex- uses in adventitia and media of arteries plexuses on veins too nerve endings in arterial wall and in glomeruli along the capillaries
KALPMANN and GOTTLES 1931	Rat guinea pig cat dog man		From periarterial plexuses are build up peritubular plexuses, in cortical as in medullary areas, on membra- propria with fine varicose branches and endings on membrana propria and between epithelial cells
DAMBRIN 1932	Man dog rabbit horse rat pigeon chicken toad frog	Cajal (modified)	id
KUBO 1933			Arising from periarterial plexus exists a peritubular plexus outside membra- propria with various endings (bulbs intra) even between epithelial cells

TABLE 1 (Continued)

TABLE I (Continued)

Name and Year	Material	Methods	Observations	
			1 Vessels and connective tissue	2 Nephron itself
Spinal parasympathetic innervation				
KANDA 1933	Pigeon, dog, rabbit	CAJAL (modified) Experimental study	Medullated and non medullated periaxonal, and periaxonal nerves to pelvis and calyces Small number of fibers inside BOWMAN'S capsule of coeliac plexus resected in dog after 24h, nerve hypertrophy, after 72h, nerve degeneration	Peritubular plexuses with endings on membrana propria (?) No intracellular endings, no secretory nerves
NAGAI 1935		Injection of contrast substances into nerves		
KUHO 1935		I Experimental study of nerve-poisoning II Unilateral cervical vagotomy, uni- or bilateral abdominal splanchnectomy III Excision of coeliac plexus, with coeliac ganglion	I Various degrees of swelling, atrophy and disappearance II Nerves intact III Degeneration of nerves	In renal hilum, thick medullated fibers larger than 6 micra In renal parenchyme, thin medullated fibers, between 3 and 5 micra
MONTICONE 1940			No original microscopical researches	
DE MUYDER			See text	

<p> <small>NO</small> OBERLING 1944 </p>	<p> Man </p>	<p> GROSS SCHULTZE </p>	<p> Rich plexus along vas afferens (part of it coming from the nearby parenchyma with endings on cells of vascular wall (Possibly of presence of medullated fibers) Thin fibers entering glomerulus and fibers to outer layer of BOWMAN'S capsule Bulk of fibers turning around glomerulus to end in near by parenchyma (by pass) </p>	<p> No data on secretory nerves </p>
<p> EFTELIN and SORELO 1946 </p>	<p> Man (human foetus) </p>	<p> Reduced silver impregnation </p>	<p> Periarterial plexuses Thin and thick fibers (receptor vasomotor and vasoconstrictor) Free interstitial nerve endings in connective tissue arising from thick fibers giving off thin branches (some of them for vascular channels) </p>	
<p> HARVAN and DAVIES 1948 d 1948 </p>	<p> Cat rat Mouse rat cat macaca </p>	<p> BODIAN </p>	<p> Periarterial nerves forming a complex of nerve fibers pervading the perivascular space of the glomerulus endings in perivascular tissue of glomerular tuft Coiled vessels between arteries and veins with epithelioid modifications in renal sinus richly supplied with nerves Many medullated nerves </p>	<p> Nerve endings in epithelium of convoluted tubule (TGI) </p>
<p> KROCHER H 1950 </p>	<p> Man (foetus and adult) </p>	<p> BALSCHOWSKY GROSS (thick frozen sections) </p>	<p> Terminal reticulum in outer layers of vessels and outside of BOWMAN'S capsule as well as on glomerular tuft </p>	<p> Perivascular nerves give off non medullated branches forming a terminal reticulum on the convoluted tubules </p>

The other references are given in Table I. This table shows that nearly every possibility has been described as a fact and that nerves have been demonstrated at one time or another in every single part of the kidney. Such a table demonstrates the widespread discrepancy among the various results and emphasizes the need for renewed investigation with a reliable histological technique.

The principal unsolved problems, for the time being, may be stated as follows:

- 1 Are there intra epithelial nerve endings in the nephron, to which a secretory function might be ascribed?
- 2 Is there any special nervous device regulating the blood flow through the glomerulus, and, secondarily the blood supply to the tubules?
- 3 Is there any evidence of a connexion between the renal nerves and the source of hypertensive mechanism?

These problems are closely related to various forms of pathology, including nephritis or nephrosis, nephrosclerosis, high blood pressure, crush-syndrome, eclampsia, and even neoplasms.

C MICROSCOPICAL DATA

The embryology of the third, permanent renal organ of the higher vertebrates (metanephros) is well known; it develops from two "anlagen" a metanephrogenic blastema and an ureteral bud.

The ureteral bud arises from the pelvic portion of the wolffian duct and grows cephalad towards the lateral lumbar mesenchyme where the metanephrogenic blastema develops. The blastema appears as a condensation of lumbar mesenchyme which the branching of the ureteral bud splits into small cellular masses, the spheric isolated masses assume early the shape of an inverted capital S while a lumen appears in their central part, they form thus a tubular sketch. The half of the S directed towards the hilum forms BOWMAN'S capsule, while the peripheral half differentiates into the tubule itself, including the "pars intermedia" at the junction with the ureteral bud, the latter forms the "tubuli recti" and the excretory system proper. These two "anlagen" have their individual blood supply. Our studies show that they have also their individual nerve supply.

The nerves reach the kidney (metanephros) between the 38th and 43rd day (30 to 55 mm) in the sheep embryo, and before the 9 mm stage in the mouse embryo (personal observations). According to PIRNER (1949,¹⁶) fibers reach the kidney on the 5th day of incubation in the chicken embryo, on the 6th day of incubation, VAN CAMPENHOUT (1931,¹⁷) saw the renal plexuses around the origin of renal arteries, but no intrarenal fibers.

The nerves pervade the kidney along two different pathways. They follow the blood vessels of the hilum, mainly the renal artery, or the ureter and



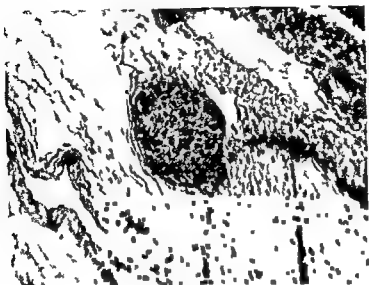

THE NERVE SUPPLY TO THE KIDNEY

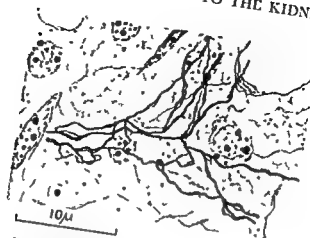

FIG 7 High magnification of drawing of the nervous plexus applied on the wall of the uretero-pelvic junction of a newborn mouse. Reduced silver impregnation

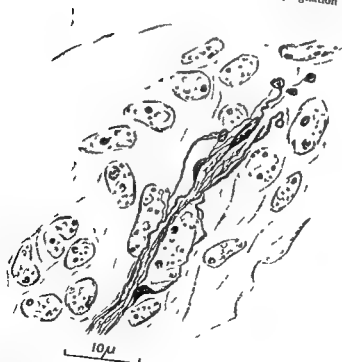

FIG 8 Bunch of nerve endings in the outer layer of an intrarenal arteriole, in a 10 mm mouse embryo. This drawing shows very clearly the syncytial disposition of the fibers. Reduced silver impregnation

eventually its blood vessels. In both cases, they finally arise from the plexus surrounding the aorta and the iliac arteries and the ganglia spread along these vessels. Sometimes fibers arise directly from the ganglia of the lumbar sympathetic chain. This set up becomes obscured as the embryo grows. We never demonstrated nerve fibers entering the kidney through the capsule or



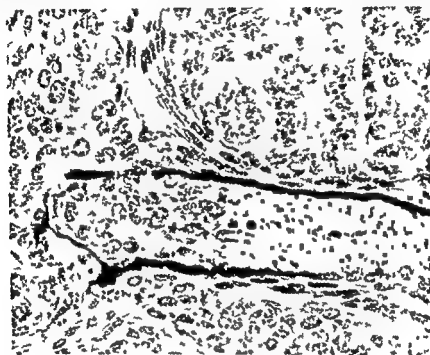

Fig. 9. Periaortic nerve plexus in a mouse embryo. The artery is between two lobes of the wall is built of flat endothelial cells, epithelial muscle cells and a few fibroblasts surrounding the nerve fibers. 14 mm mouse embryo. Nonidez reduced silver impregnation.

the convexity of the organ. If such fibers exist, they are probably unimportant under normal conditions.

Entering the kidney through the hilum, with the vessels and with the ureter, the nerves form plexuses in which it becomes difficult to recognize the fibers belonging to either group. This question though may be answered to a certain extent by embryological studies. At the stages where it remains possible to follow the ureteral nerves as such, they do not extend any further than the insertion of the calyces on the papillae, while the vascular nerves branch all through the renal parenchyme along the vessels up to the outer limit of the cortex.

The "ureteral nerves" should be distinguished from the fibers supplying the ureteral vessels, although they have the same origin both arise from the plexus and ganglia surrounding the iliac arteries, where these are crossed over by the ureters, branches also come off other ganglions lying deeply on both sides of the rectum, the uterus and the bladder. The "ureteral nerves" form a loose

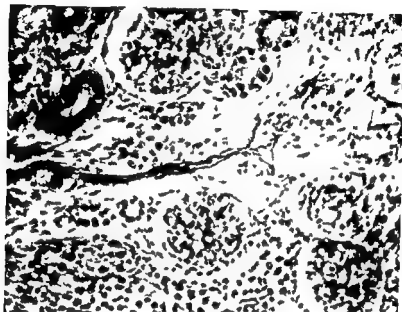

FIG. 10. The nerves of the interlobular artery of a 20 cm human foetus with the finest twigs extending along the preglomerular arteriole. Reduced silver impregnation.

network in the outer layer of connective tissue surrounding the ureter, they reach downwards the outer layer of the bladder and upwards the renal pelvis. From this plexus small branches and isolated fibers enter the muscle coat of the duct where they form very simple knob- or ring-like endings between or upon the smooth muscle cells, we never saw them entering the mucosa. On their way towards the pelvis, and mainly in the vicinity of the uretero pelvic junction they may come in close contact with cells which in the early stages resemble sympathoblasts, at later stages small islets of ganglionic cells may be found there although infrequently. We saw, for instance, a typical micro ganglion in the outer layer of the pelvis of a young mouse, where the main nervous network is located, this network branches off and sends tiny fibers to form a much looser plexus closely applied to the muscle coat, with knob- or ring-like endings between the muscle cells or upon them.

In the renal parenchyme, the "vascular nerves" follow mainly the branches

of the arteries, and the veins to a lesser extent. Here again, the bulk of the nerve supply is to be found in the adventitia, it forms a well developed plexus from which smaller branches arise, entering eventually the media where they end always in the same fashion fan-like, knob-like, club or ring-like terminal en-

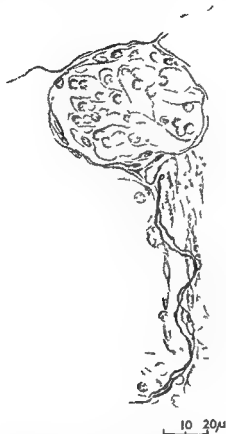

FIG. 11 The nerves on the afferent arteriole
different levels are drawn on the same picture
Adult mouse reduced silver impregnation

largements upon the muscle cells. Not a single fiber was ever seen coming in close contact to the intima.

In connexion with the periarterial plexus one may find intrarenal 'micro-ganglia'. We found them in young mice where they may be rather frequent in some individuals, and lack completely in others. We found but one ganglionic cell in the renal cortex of an adult mouse, along a small artery. In one case, in

a young mouse, one of the little nests of nervous cells was accompanied by a few epithelioid cells, surro tiny paragan-
 glionic body. Ganglionic sometimes in
 large numbers in birds a red to in due
 course. The existence of intrarenal nervous cells is thus a fact; its importance,



FIG. 12 Nerve cell in the outer layer of an intrarenal arteriole. Newborn mouse
 RANTON'S silver impregnation Drawing oc 16, obj 100 mm.

of course, is open to discussion. As several authors reported their existence and other ones denied it, it may be of interest to point out that reviewing the literature on intrarenal nervous cells, and on innervation of the kidney as a whole, is a particularly trying experience and that care should be taken to find out what the authors report as actually seen by themselves or what they quote from other works; it is also of utmost importance to have a precise idea of the material studied, the extent of the study and the technique used. We expressed our views on the technique previously. It should be borne in mind that the existence of one particular structure found only once, figured in an original paper and quoted or reproduced afterwards by the majority of the authors may outweigh some other extensive and unsuccessful researchwork of

long duration, and thus give the false impression that such a structure is frequent simply because it is oftentimes quoted. We thus underline the assertion that after an extensive search through the sections of several hundreds of kidneys in various mammals, we only found intraparenchymatous nervous cells in the conditions described above. Some results raise the question as to whether

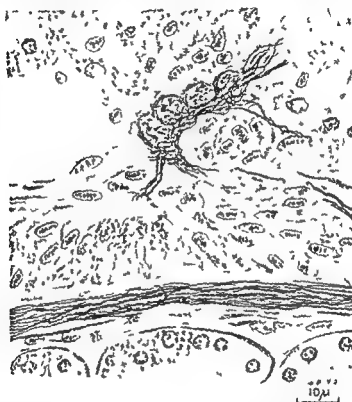

FIG. 13. Intrarenal microganglion at the bifurcation of an interlobar artery. Newborn mouse, reduced silver impregnation. Drawing of 16 obj. 100 mm.

the characterization of a nervous cell in the kidney should be the same as anywhere else in the body. To illustrate this point, we cannot do better than quoting first, one of the earlier works on the subject: 'ganglionic enlargements, sometimes of considerable extent, occur among the fibers adjacent to the blood vessels, or even separate from them, and on the whole, local enlargement of nerves throughout the kidney is not infrequent. Varicosities of the smaller fibers occur everywhere. Owing to the intensely black staining no cell structure is visible in these local ganglia, nor can nerve cells, strictly speaking,



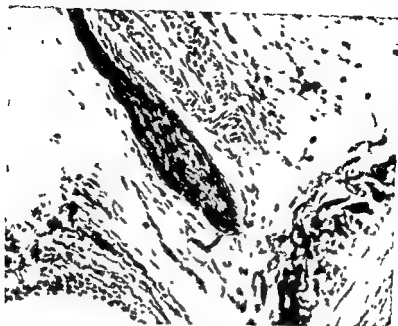

FIG. 14A and B In the kidney of a dog, a nerve fiber enlargement among normal looking fibers, may be followed on a few serial sections without showing any nucleus ?pseudo-nerve cell (Low and high magnification) Rogers' silver impregnation on slide

NORMAL INNERVATION OF THE KIDNEY

be made out within the limits of the kidney". (BERKLEY, 1893, "P. 410). We might also mention KUBO's (1933, "I") description of ganglionic cells in the renal system including a normal form which is found mostly in the hilum of the kidney, and microganglionic cells found in the pelvis and the calyces of all



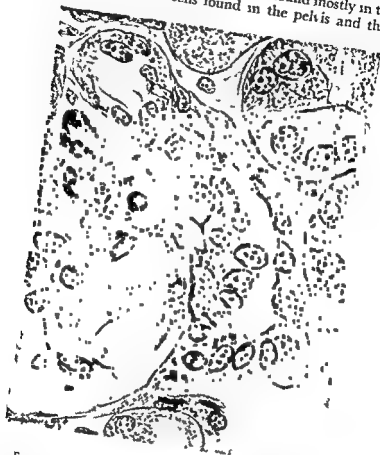

FIG. 15 The nerves of the vascular pole of the glomerulus run on the base of the macula densa between the glomerulus and a slightly oblique section of TC II Adult mouse reduced silver impregnation Drawing of 16 obj 100 mm

104

animals, and in the medullary of the dog, KUBO states: "Über das Vorhandensein dieser Mikroganglienzellen wurde von jeher viel diskutiert, besonders sind die Ganglienzellen in dem Mark die bisher von niemandem beobachtet wurden"

We believe that similar criteria should be applied to cell bodies as to nerve

fibers one should recognize as nervous cells only these which exhibit well established marks of "neurality" Let us repeat that such cells are found scarcely and irregularly, in the vicinity of the main nerve

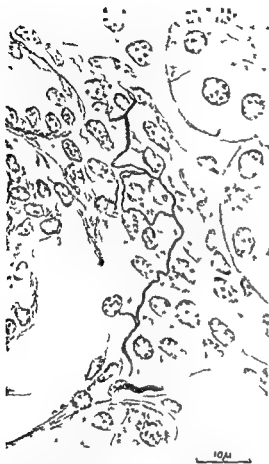

FIG 16 The same on next serial section under a higher magnification to emphasize the irregular course of the fibers

... these fibers may be obvious when they reach the media of the afferent artery, they become thicker, irregular and even seem to branch off. We never saw them entering the glomerular tuft, they always short circuit it and pass from the afferent to the efferent artery without extending along the capillary bed enclosed in BOWMAN's capsule, usually they cross the triangular space bordered by the two vessels and the second convoluted tubule (T C II). We first noticed in mouse embryos the fact that nerve fibers followed the basal aspect of T C II between the afferent and efferent glomerular vessels. Later on, we had a good opportunity to study the structure of such fibers in one case which we published (1945, 36). In an adult mouse the juxtaglomerular complex, submitted to silver impregnation could be studied through a series of slightly oblique sections, the branching of two or three main fibers closely applied to the differentiated segment of the tubular epithelium called "macula densa" (ZIMMERMANN) (see p 39), and the rest of the nerve fibers.

ance was obvious, with irregular accounts partly for the mass staining (MASON'S trichrome, for instance), another group of these fibrils shows up very clearly after silver impregnation for reticulin (FOOT), the basal meshwork surrounding the tubule has a fan like dispersion towards the hilum of the glomerulus.

Sometimes, however, the course of the nerve fibers is different, instead of



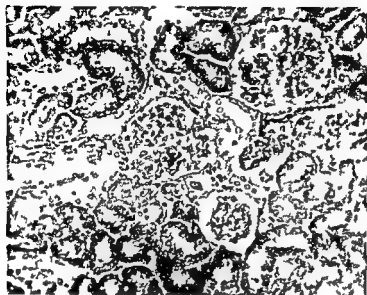

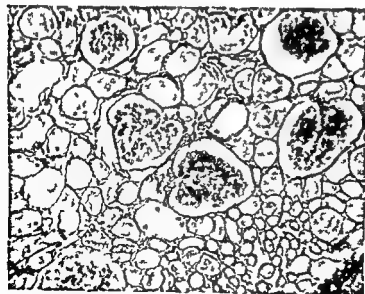

crossing over the vascular root of the glomerular tuft, they circle around the outer wall of BOWMAN'S capsule, passing near the neck of the first convoluted tubule (T C I) and giving off an eventual twig to the capsule itself. Afterwards the fibers run along the efferent artery without any remarkable change in their morphology, they follow branches of the efferent artery supplying the renal cortex, where they thin out and fade off between the capillaries and tubules. Between capillaries and tubules, the nerves are linked mainly to the former according to our repeated observations, this is in contrast with the situation at the glomerular root where the nerves are closely applied to the basis of the "macula densa".

It should be pointed out that nerves are never found in the medullary area proper, which they do not seem to enter, either from below upwards along the insertion of the calyces (ureteral nerves), or from above downwards with the capillarization of the efferent artery (vascular nerves). This point is remarkable. It emphasizes the dual embryological origin of the metanephros. The ureteral nerves correspond to the ureteral bud growing cephalad to meet the metanephrogenic blastema. The metanephrogenic blastema receives its nerve supply from the bundles following the vessels and dividing up all through the cortex. The ureteral nerves on one side do not reach the collecting tubules opening into the papillae, the medullary capillaries of the efferent artery, on the other side, do not appear to be followed by nerves. Therefore, a sort of "no man's land" exists between the zones corresponding to the two main components of the kidney (ureteral bud and metanephrogenic blastema). This territory, apparently free of nerves, is the medullary area proper.

The nerve supply to the arteries is inseparable from the innervation of the nephron itself, as a matter of fact, a nephron cannot be considered as a mere tubule, but the neuro-vasculo-tubular unit should always be referred to as a whole. From the first part of our description, it may be inferred that so called "secretory" nerves do not exist, in fact, we never saw fibers ending on or in the wall of the tubules, although we frequently demonstrated in our sections nerve endings on the vessels, and on the walls of the pelvis, for instance.

Spread on the basis of the "macula densa", the nerves come in close contact to the renal epithelium, the same happens to a lesser degree when they circle around the glomerulus and pass in the vicinity of the neck of the T C I. Otherwise, whenever a nerve is seen close to a tubular epithelium, it may always be shown to be even closer to a vascular channel of some sort, again, nerves, in our

a relationship
observers described

plexus on each side of the basal membrane with perforating anastomosis, intercellular and intracellular nerve endings of a great variety of shapes, particularly well shown by methylene-blue staining. This method is apparently not

NORMAL INNERVATION OF THE KIDNEY

25

reliable, and its results should not be accepted without checking them by other techniques (see for instance Hirt's criticism of the method). Very often after silver impregnation, an impression of intraepithelial nerve ending may be gained, but a closer study on serial sections reveals that the "ending" is but the cut end of a fiber running obliquely between the tubules. One more word about the glomerular arteries in the present state of our knowledge, it seems that they always are the result of atrophy of corresponding glomeruli, consequently their nerve supply is no particular problem.

We found the innervation of the veins much more interesting than expected. The origin of the nervous meshwork situated in the adventitia is the same as the origin of the periarterial plexus, and both networks have such intimate connexions that very often the venous nerves appear as mere twigs arising from more important arterial nerves. The silver-impregnated fibers in the walls of the veins would not be worth any particular description, if their loose network would not be supplied with special endings.

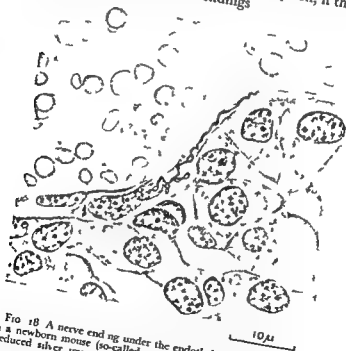

FIG. 18 A nerve ending under the endothelium of a renal vein in a newborn mouse (so-called pressoreceptor type). Reduced silver impregnation. Drawing oc 16 obj 100 mm.

Nerve endings, ring or pear shaped may be found on the outer surface of venous endothelium they may be isolated or form a sketchy corpuscle,

resembling one of these presso receptors described by NONIDEZ (1937, "1941, "3) in the large veins of the cardio pulmonary area

Sometimes a nerve bundle comes very close to the venous endothelium, sometimes it bulges into the lumen of large veins, covered by an endothelial sheath. These pictures are very clear and the nerve can usually be traced on a

FIG. 19. Intravenous nerve bundle in the inferior vena cava of a 10 mm mouse embryo. Compare the irregular structure of the intravenous nerves to the smooth appearance of the extravenous fibers in the right lower corner. Reduced silver impregnation Oc 16 obj 100 mm

few serial sections in new born animals, one wonders if the absence of such formations in adults is not due to the difficulty of following a much longer track in large vessels on a great number of serial sections. Anyway, in young animals such a set-up undoubtedly exists. Sometimes, the nerve bundle does not cross the vein, but goes back to the same side of the wall after running parallel to it. In embryos, an interesting modification appears in marked contrast with the surrounding nerves, the intravenous fibers are covered with spikes ending with a tiny knob on the inner wall of the sheath, the nerve has the general appearance of a bundle of barbed wire. The sensory value of such an apparatus seems obvious, as no other function may be considered. Compared to other nervous apparatuses elsewhere in the body, it seems hard

NORMAL INNERVATION OF THE KIDNEY

27

to believe that such a definite structure as this one would be without any function whatsoever. The same applies to the more important structures that we shall describe and discuss now.

We were able to study extensively, in mouse embryos and young mice, intravenous nerve endings, which were fortunate enough to find them later in human embryonic material. These endings are of two different types labelled A and B in our previous publications, when A and B are present together they form a complex which we called C. In order to give an accurate description of the type A and to make it readily understandable, we better follow its histogenesis as we reconstitute it from serial observations on mice. A nerve fiber runs outside the wall of a renal vein, along its course, on a length of several micra, the fibers enlarges and instead of being like a black stripe after silver-impregnation, it shows a bundle of tiny neurofibrils loosened in a pale brown background surrounded by a thin black sheath. As the loosening of the neurofibrils and the diameter of the main fiber increase, apparently a similar phenomenon to that so obvious in arteriosclerotic vessels takes place the modified segment seems to increase in length between its two fixed extremities and it takes the shape of a horse-shoe that horse-shoe has always its convexity towards the endothelium, and it bulges into the lumen of the vein, covered by a thin layer of intima, no media being interposed between the intima and the nervous structure. The two extremities of the horse-shoe come closer together while its main body bulges more and more in the lumen of the vein up to several micra, the whole horse-shoe undergoes then a process of approximation of its two branches which finally become fused together creating a pear-shaped mass, the dual origin of this mass is suggested by a small hole in its middle due to incomplete closure, or a dark axis running from the pedicle to the middle of the mass of neurofibrils where it enlarges a bit, there are the fused surfaces of

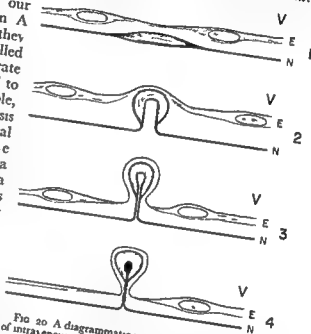

FIG. 20 A diagrammatic reconstruction of histogenesis of intravenous nerve endings in young mice. For further comment see text.
V lumen of the vein E endothelium N nerve fiber

the inner part of the sheath of the horse-shoe. At that time generally the bulging has increased and the pear-shaped corpuscle is now related to the main nervous fiber underlying the endothelium by two thin fibers which are sometimes twisted and always surrounded by a very thin film of cytoplasm. The modified fiber forming the pear-shaped corpuscle may have a branch, ending

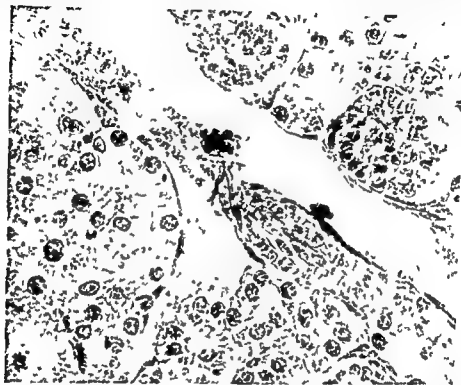

FIG. 21. A bunch of intravenous nerve endings in the kidney of a newborn mouse. Another group of endbulbs on the left is less clearly defined. For the relationship between these and the perivascular plexuses see p. 68 fig. 45. Reduced silver impregnation (NOVIEZ).

by a little ring, included in the main body of the corpuscle and confusing the picture sometimes. Corpuscles of the type A may be isolated but more frequently are found in little bunches of a few units. According to variations of silver impregnation or to hazards of orientation of the specimens before section, the type A may appear to differ from time to time from the description given above, although this picture represents the complete corpuscle as usually found under optimal conditions in human material and in mice.

The type B is very simple, a branch of a main nerve fiber takes off, usually at right angle, and bulges in the lumen of a vein, covered by a thin film of cytoplasm, it ends by a small knob or ring and may well be the equivalent of

NORMAL INNERVATION OF THE KIDNEY

29

one of the appendages described with the type A. Several B endings may be crowded on a small area of the vein, or may be mixed up with a group of A endings forming thus a C complex. One more word should be added to this description in a C group one may find various aspects of the above described A formations so that by looking at one complex, one may get an idea of the



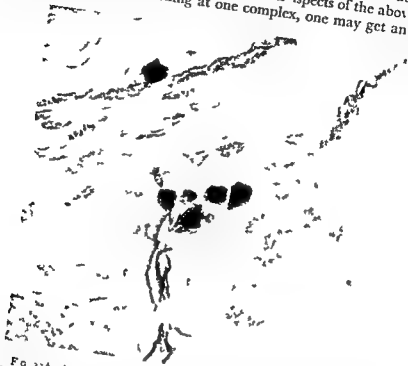

FIG 22A. An intravenous nerve ending in the kidney of a 20 cm human foetus. The low magnification shows how the end corpuscles bud from the trunk of nerve fibers when they cross a small cortical vein. The higher magnification (fig 22B and C) focused on two different planes shows first the intimate structure of the corpuscles then of the pedicle. The red blood cells are clearly seen on fig C. Reduced silver impregnation.

process of differentiation of the whole structure. When several fibers bulge into the lumen of the vein in the same area they generally are inclosed in one pocket of cytoplasm and the pedicle is broad, the formation being sessile. Otherwise, as we have said before, the pedicle may be long and thin, and the question arises whether many of these endings are not torn from the vascular wall during the various stages of embedding or other stages of the histological technique. This may account for not finding sometimes the typical pictures or finding them very scarcely although one sees stumps of fibers crossing the level of the venous wall, and roundish or pear shaped reticulated



FIG. 22B

FIG. 22C

corpuscles free in the lumen of the vessels. We must keep this in mind when we state that we never found any intravenous endings in adults, and remember that successful silver staining of nerves is very difficult to obtain, especially in

the kidney, after the first weeks of life. On the other hand, the results are very gratifying during the embryonic stages and the only satisfactory pictures in human material were obtained at the stage of 20 cm.

Our series of silver stained mouse embryos being by far the most complete, we were able to study with accuracy on that material what happened to these endings during the early stages of development. They appear first in the main trunk of the renal vein and afterwards they bud all over the venous tree when the veins become gradually supplied with nerves. Before that renal stage, the nerve endings may be found in the main venous trunks of the abdomen, from which they seem to disappear while they get more and more numerous in the kidney, as if some function was taken over, step by step, by the latter organ. Whatever this function may be, will be considered briefly later on, after reviewing data collected on the juxtaglomerular apparatus.

We previously alluded to the difficulty of interpreting the nature of nerve fibers according to their greater or lesser affinity for silver salts, and stated that a good test was the existence of an important sheath of myelin or not. The existence of myelinated fibers in the renal parenchyma has been a matter of some discussion, we are now definitely convinced of their existence. After birth one can find at least one or two of them, even by such



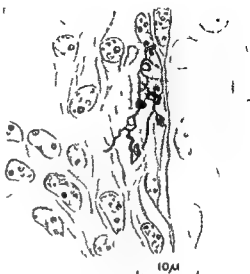

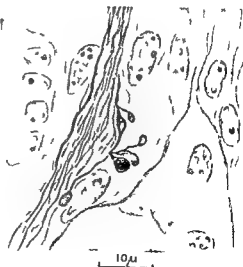

FIG. 24 Another subendothelial ending on the same vein. The vein is cut obliquely and seems to end blindly on the drawing.

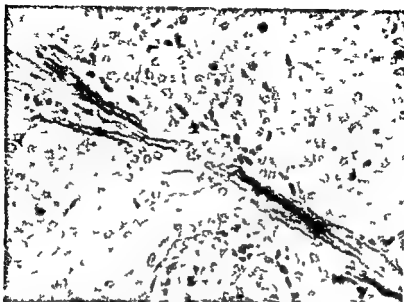

FIG. 25. Medullated nerve fibers in the kidney of a young girl in this case the amount of nerve fibers is exceedingly great and every myelin sheath is not stained. Masson's trichrome after fixation in HOLLANDER'S fluid.



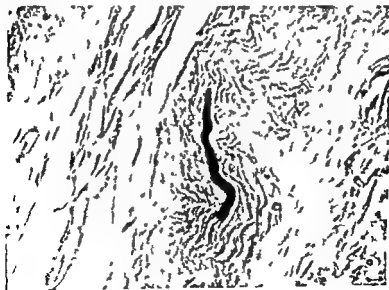

techniques as MASSON'S trichromic stain in the large nerve bundles entering the hilum of practically every kidney. Their course in the parenchyma has not been ascertained in every case but at least two features are firmly established: 1. myelinated fibers follow the branches of the artery as far as the hilum of the glomerulus and may be found lying on the muscular coat of the preglomerular



FIG. 27. A free nerve ending in the connective tissue between the medulla and the cortex of the kidney of a 20 cm human foetus. The main fiber branches off to the left of the picture; one of the branches (uncolored here) reaches a lymphatic channel. Reduced silver impregnation.

arteriole. 2. myelinated fibers end freely in the connective tissue between the medulla and the cortex of the kidney; they lose apparently their sheath and branch off in every direction, the last branches showing thickenings at their extremities. These fibers are probably sensory, carrying impulses from the kidney to the nervous centers. The possibility of the preganglionic nature of

the bloodflow throughout the kidney by means of short reflexes, the so-called axon reflexes, in which the subendothelial venous nerve endings may act as receptor endorgans.

Wishing to have an over-all picture of renal innervation in the classical

sense of the word, and taking into account only the observations which stand beyond any doubt, we are brought to the conclusion that the kidney is very well supplied with nerves, its "reactivity", especially as far as its vascular bed goes, must be a very important factor indeed. This impression will be reinforced by the following chapter devoted to the juxtaglomerular apparatus, a complex impossible to overlook in any study of renal innervation.

CHAPTER II

The normal juxtaglomerular apparatus

THE data presented in this chapter were not collected in the same order as they are given here. Study of pathological specimens and of some adult kidneys made it necessary to go back to early stages of development which will be

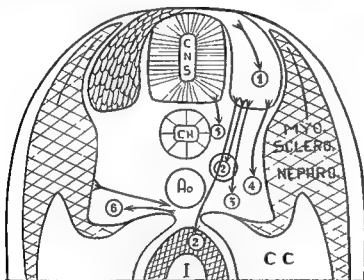

FIG. 28. A diagrammatic representation of the derivatives of the neural crest and the origin of the renal blastema. From the neural crest derive

- (1) —
- (2) —
- (3) —
- (4) —
- (5) —
- (6) —

ventral root and by (6) the migration of the presumptive nephrogenous material.

Myo stands for myotome, SCLERO for sclerotome and NEPHRO for nephrotome. CNS Central nervous system, CH Chord, Ao Aorta, I Intestine, CC Coelomic cavity.

described first
appear normal
are conscious
of our presentation

A transverse section through the lumbar region of a mammalian embryo, before the first appearance of the renal blastema, shows the neural crests arising from the neuro-ectodermic angle and bulging ventrally. Besides the ganglionic cells of the dorsal roots, the material of the neural crest gives rise to the sympathetic ganglia, the paraganglionic cells such as the medulla of the suprarenal, and SCHWANN-cells, but a close study of the lower limit of the neural crest reveals that some of its cells undergo a mesenchymatoid transformation and become quite similar to pure young mesenchymatous cells present in that region. This suggests the existence of an ectomesenchyme or mesectoderm, lateral and ventral to the spine, in the abdominal area, as exists in the cephalic part of the embryo.

Definite proof of the existence of a cephalic mesectoderm has been given by various authors, and its fate has been studied very accurately. It is known to give rise to connective tissue, cartilage, etc. (STONE, 1922—1929, ⁸¹ ⁸²) (VAN CAMPENHOUT, 1931—1937, ⁹ ¹⁰²) HILBER (1942, ¹⁰⁰) demonstrated by his experiments on amphibians (*Triton*, *Bombinator*) that the neural crest in the truncal area becomes mostly mesenchymatous and migrates caudally, giving rise to a typical mesectoderm of neurectodermic origin.

GRUENWALD (1939, ⁸⁶, 1943, ⁸⁶) concluded from his studies of the differentiation of the metanephros, that nervous tissue may induce a mesonephric-like differentiation of the metanephrogenic blastema in the chicken embryo. VAN GEELTRUYDEN (1946, ¹⁰⁹) pointed out that nervous tissue may induce the production of nephrons by the mesonephrogenous blastema in the absence of the ureter, (which induces it normally). He showed that the mesonephrogenous material migrates to and fro between the nephrotome and the mesenteric root, where the neurectodermic elements migrate at the same time. The lumbar ectomesenchyme may thus contribute to the constitution of the renal blastema. The induction by nervous elements of a differentiation in a renal anlage may be linked to the presence of a neurectodermic material.

In the lumbar region where ectomesenchyme would be present, the renal blastema appears at a later stage. The ureteral bud growing cephalad out of the pelvis, encounters this mass of mesenchyme composed of young cells closely packed, and divides it up by branching regularly in the same way as the bronchial tree (LUDWIG, 1949, ²³). As we recalled previously (p. 12) the small balls of blastema isolated on each side of the ureteral branches undergo several changes: a lumen appears, to form vesicles which become rapidly S shaped, the lower curve of the S is the anlage of BOWMAN's capsule and its upper end includes the "pars intermedia" or junction between the nephron (or true renal unit) and the collecting system. A close study of the differentiation of the nephron, points to two facts which are of definite importance: very early a vascular lumen appears in the concavity of the lower branch,

their broad end, and those cells close to the base stand on an early basal membrane by an enlarged foot. While the tube stretches and becomes more and more twisted, the epithelium progressively gains its adult appearance,

glomerulus, maintains its embryonic appearance, in contrast to the neighbouring segments. It resembles a young neuro epithelium. It is not unusual to find in relatively early stages a discrimination between two types of cells: some are swollen, roundish and of a light shade of pink, others are red and taller, with an enlarged upper extremity bulging in the lumen of the tubule, with a narrow junction at its middle and lower thirds, and an enlarged foot resting on the base of the tubule. These more or less hour-glass shaped, acidophilic cells, generally border on both sides a clearer cell, their curvatures fitting its ovale shape. Differentiation will now proceed until it becomes very obvious in certain adults, where we noticed it first.

In the mean time, the glomerular tuft develops. It has been shown by DE WINIWARTER (1943,⁴⁹) and confirmed by us that the endothelial channel enclosed in the early BOWMAN's capsule becomes surrounded by mesenchymatous cells which very early assume an epithelioid appearance, this primary vessel is thus an artery, and the same appearance is easily found early in the development of any renal artery, as in arteries elsewhere. The inner layer of BOWMAN's capsule, at this stage, is represented by a columnar epithelium in striking contrast with the outer layer which is very early flattened out and endothelioid. The inner layer begins then to show folds, in which expansions of the primary artery grow, giving an early and sketchy picture of the glomerular tuft. An interesting point is that the epithelioid cells surrounding the primary artery maintain their appearance for a very long time while similar cells all over the arterial tree in the kidney gradually differentiate into smooth muscle cells, a process which eventually takes place in the glomerulus itself later on. Undoubtedly, the muscular coat, or media, of these renal arteries is originally composed of cuboid cells appearing epithelioid in sections. These epithelioid cells of the glomerular artery remain embryonic and in close contact to the tubular segment which remains embryonic too. Further differentiation gives every reason to believe that these embryonic looking structures represent the "anlage" of the juxtaglomerular apparatus which thus may be

distinguished from surrounding material ever since the early stages of development.

The full details of this process have already been published in a paper (1948, ⁴), in which we pointed out how uneasy it was to give precise chronological landmarks for these phenomena, as they happen over long periods of



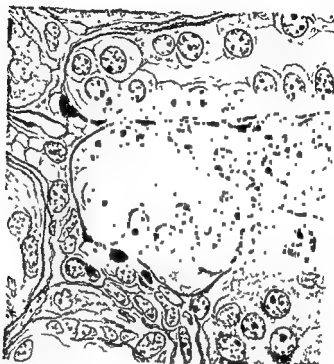

Fig. 1. — *Glomerular capsule and surrounding cells.*
 10
 5
 0
 0

time in the successive generations of nephrons which develop inside the kidney during foetal life. Obviously they will be present more often at the periphery of the kidney than in the depths of the parenchyme where the older generations are located, this may explain, to a certain extent, the presence of the modified muscle cells, in the adult kidney, usually in the outer half of the cortex, although an alternative explanation may be afforded by relating their appearance to a peripheral decrease in blood pressure; (see p. 70 and sq.).

As we said before, the epithelioid cells of the glomerular artery finally become smooth muscle cells. On the other hand, the juxtaglomerular segment of the renal epithelium may be found undergoing a more pronounced differen-

tation By this time it is obvious that this segment belongs to the second convoluted tubule and represents the so called "macula densa" (ZIMMERMANN, 1929,¹ 1933,²) Obviously the "macula densa" or 'palisadic segment' differentiates before the nerves reach its vicinity

In the later half of foetal life and after birth very definite changes may be



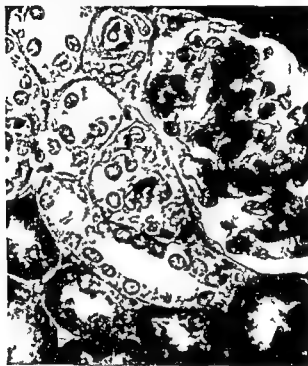

FIG. 1
young
n the
coated
macula densa with a vacuole under one of the dark cells the
afferent arteriole is in the upper part of the picture (Masson's
trichrome)

seen in the macular epithelium, although in some cases they are not evident. A remark should however be made in order to get the best results and the clearest pictures, fundamental rules of a sound histological practice should be applied which are too often overlooked when surgical or pathological speci-

cells may extend beyond the limits of the macular segment, but it reaches its highest degree on this particular spot. The presence of so called "vacuoles" makes the picture a bit more confused, these vacuoles appear in the basal part of the macular cells, and were noticed by various authors. A close study on serial sections reveals, however, that if the existence of vacuoles is possible, it



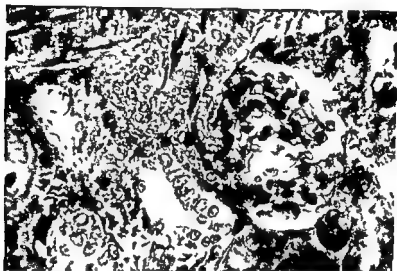

trichrome

is also frequently possible to trace the origin of the so-called "vacuoles" to the lumen of the T.C. II, with which they are connected by small intercellular channels, being thus true diverticula of the lumen of the tubule. These tubular processes are usually located between the main body of acidophilic cells and their basal expansions. The narrow intermediate parts of the cell bodies are lateral to the diverticulum and the whole picture represents some sort of a bridge like structure which reminds us of the epithelium of CORTI of the inner ear. Between the acidophilic cells (A) one finds ovoid cells (B), less slender than the previous ones, and resting in alveoli build by the fuchsinophilic elements. Comparing further these two types of cells, the cytoplasm of the A cells with its closely packed, extremely fine, red granules looks more like an homogeneous mass, in the middle of which a dark staining nucleus assumes the same shape as the upper half of the cell. In the B cells, the granules are coarser and diluted by a mass of clear watery fundamental substance in the middle of which floats the nucleus, this nucleus is generally round and clear, but

sometimes sickle shaped on sections and excavated in the fashion of a bowl. In this case, the concavity of the nucleus may be facing a vacuole, by far the most frequent in a basal corner of the cell (or between two cells). The study of various aspects of these clear cells conveys the impression that in some cases they

leavi

betw

suggests that the B cells are only an oedematous form of the A type. Mc MANUS (1943,¹²⁶ & 1944,¹²⁹) claimed that in the cat and rabbit's kidneys the GOLGI structures seen as granules and short rods are on the side of the nucleus facing the attached pole of the cell, in the macula densa, although the usual position is immediately on the lumen side of the nucleus in the distal tubule. This would be an useful indication of the individuality of this segment if JASSWOIN (1925,¹⁰⁶) and FISCHER (1938,⁶⁶) had not described variations of the GOLGI apparatus according to temporary functional states, in various parts of the nephron, and if the process of differentiation described above did not precisely imply functional changes, in contrast to a resting stage where all the cells appear more or less the same. It is not an artefact due to inadequate fixation and staining, because every cell in the vicinity looks perfectly normal in keeping with admitted standards of health. Moreover this differentiation is prepared step by step throughout embryonic life. It is more frequently found in cases where functional disturbances of renal hydro- or hemo-dynamics may be suspected and it undergoes definite changes in pathology.

We may conclude this description. While the nephron differentiates, two juxtaglomerular structures undergo particular changes: the "macula densa"

become quite similar to components of a normal "media", but they remain capable of taking anew an epithelioid structure. The macular cells show a definite tendency to divide up into two morphological types which may be only two different functional stages. It should be remembered that these structures are in close contact with the nerves described in the previous chapter. The relationship between artery, modified muscle cells and nerves has given birth to a new concept: the "neuro myo arterial" juxtaglomerular apparatus (GOORMAGHTIGH 1932,⁷⁶ 1944,⁷⁸). This apparatus with the macula densa forms the juxtaglomerular complex (Mc MANUS, 1942,¹²¹ 123). The arterial muscle cells and the macular cells derive from the mesenchymatous "anlage" of the renal blastema, which may have a neurectodermic component, or mesectoderm. The chapters to come give us more information on a possible link between the juxtaglomerular complex and mesectoderm.

CHAPTER III

Comparative anatomy

We shall summarize here very briefly observations made on kidneys of various animals. The facts thus pointed out have a direct bearing on our study.

A ALLIGATOR LUCIUS

In the vicinity of the hilum of the kidney, the aorta, the main renal arteries and some of their branches entering the parenchyme, show suggestive features.

The media of the larger vessels consists mainly of a circular coat of smooth muscle cells. On the ventral side of the aorta and in the renal area the myocytes on one side change their main orientation and instead of being concentric to the vascular lumen, take a stellate arrangement and bud into the outer layer of connective tissue. While undergoing this change in position, they modify their structure and become larger, clearer and granular, where granulations appear myofibrils vanish (fig 32, A & B).

They assume thus a definite epithelial endocrine appearance and form small islets in the outer layer of the adventice, resembling closely paraganglionic cells. In the vicinity of the arteries where such a process takes place small groups of cells exactly similar to these come in close contact with other epithelial masses the cytoplasm of which is packed with tiny little granules giving a much darker appearance to the cell. These complexes are surrounded and pervaded by nerve fibers and the darker epithelial cells may be found mixed up with typical ganglionic cells.

The significance of the whole process may be expressed as follows: smooth muscle cells of the media migrate to the periphery and undergo an endocrine differentiation, exactly similar cells are found in the vicinity of these arteries as a component of epithelioneural complexes of a paraganglionic type. This strongly suggests that smooth muscle cells have a paraganglionic potentiality, the question arises whether these cells have a mesectodermic origin (neural crest) which would be the only satisfactory explanation in the present status of our knowledge.

So far no experimental answer has been given to this question but several observations are of interest and they all point to the same direction. The existence of a lumbar ectomesenchyme in the renal area, is highly probable.

In all mammals have shown that the muscle coat of

glomerular apparatus or may be represented by



FIG. 32A The hilum of the kidney of *Alligator Lucius* showing the budding of periarterial myocytes in the outer layer of the artery (Low magnification) Masson's trichrome

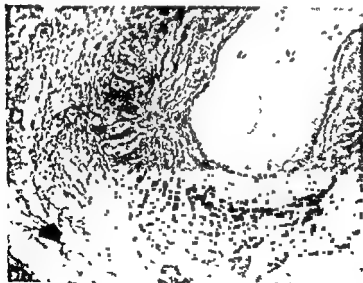

FIG. 32B The same under high magnification

logical evidence of secretory activity such as that of the granular cells of the renal arterioles of the mouse.

B. OTHER VERTEBRATES.

The hilum of the kidney of *lower vertebrates* (frog¹, salamander, turtle, a.s.o.)



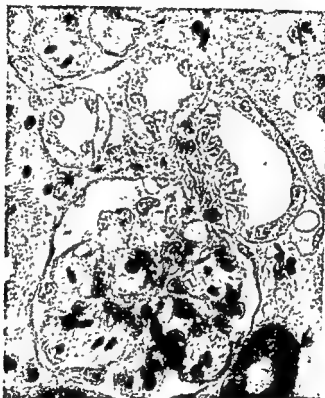

FIG. 33 The macula densa in the kidney of a frog, at the vascular pole of the glomerulus, with a definite palisade arrangement. MASON'S trichrome.

and its associated structures. The number of these cells, most of them representing the medulla of the suprarenal, but some of them not (clear cells, when opposed to dark ones filled with iron staining granules). There is nothing new about

¹ The frog kidney has typical macular structure. MUYLDER, 1930, 43. with a meso- or meta-relationship.

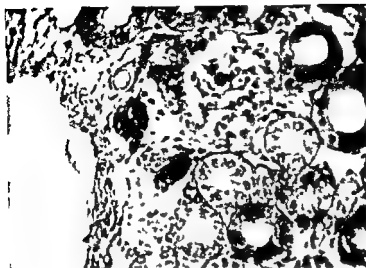

FIG. 31. Two groups of paraganglionic cells along the intrarenal vessels of the turtle: the cells are overloaded with iron staining granules. Masson's trichrome.

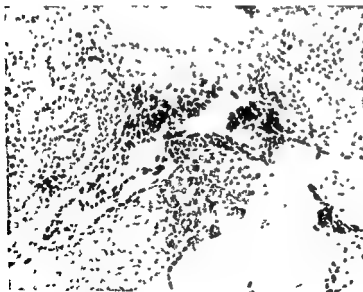

FIG. 32. In the renal hilum of a rooster: paraganglionic cells with dark iron staining granules accompany nerve cells along the renal vessels. Hemalum-Losin.

this observation (see, for instance, DA COSTA, 1939,³ and the monograph on the adrenal gland by HARTMAN and BROWNELL, 1949,³⁴)

The same observation may be made in *birds*, as we did in the kidney of a rooster, typical paraganglionic neuroepithelial bodies were present even in



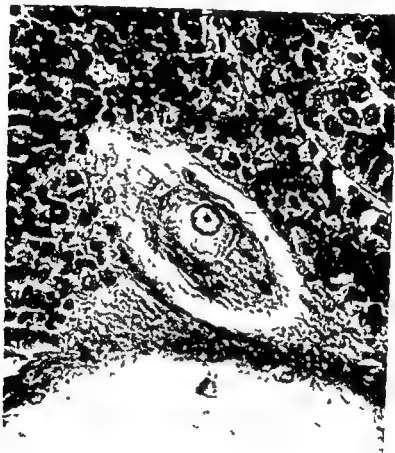

FIG. 36 A nerve cell in the kidney of the carp embedded in a nerve running alongside a large vein this is a very common feature in the kidney of old carps. MASSON'S trichrome

the midst of the parenchyme along the renal arteries (dark granular cells), besides we found at least one picture suggesting the type of transformation described in the alligator

The aorta and the kidneys of various *fishes* are of great interest GERARD (1943,³⁴) reported on glomic structures in the aortic wall of various TELEOSTEI

(*Lepadogaster Gouani*, *Lepadogaster Candolin*, *Callionymus Lyra*) when it gives off the pronephretic arteries. We described (1950,⁴²) a neurovascular complex of a glomic type in the kidney of the carp (*Cyprinus Carpio*) a great many nerve cells may be found along the vessels (arteries and veins) (see fig. 36). The aortic wall may show another type of glomus like structure which

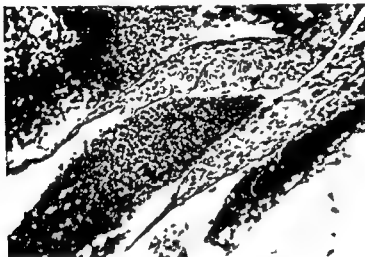

FIG. 37. Modified muscle cells nested in the wall of an abdominal artery of the carp at the inlet of an arteriovenous anastomosis. Masson's trichrome.

emphasizes the importance of this region for the general regulation of visceral blood supply.

There is a definite possibility that muscle cells of the arterial wall, in the renal area at least, have an endocrine potentiality and form epithelioneural bodies. Their link with the sympathetic nervous system would be best explained by their mesectodermic (neural crest) origin, and such an origin is, at least, possible from the morphological standpoint.

A nervous origin of muscle cells is not surprising as the muscles of the iris derive from the peripheral part of the retina which is an expansion of the central nervous system. These muscle cells are smooth in the mammals and striated in birds. They have been compared to the epitheliomuscular cells of the Coelenterata. From our viewpoint no difference should be made between striated muscle cells and smooth muscle cells as we remember the structure of the human oesophagus, or the smooth and striated muscle coats of the intestine of the perch, for instance.

One of the two types of muscle cells is not unfrequently found in close

relationship to nerve cells, as in cerebellar tumours, nerve sheath tumours and renal tumours where they would originate from the same stem, in MASSON's opinion

"In so far as the reality of the genetic relationships between muscle and nerve tissue is concerned, different facts argue in its favor in the same fashion as do the renal adenosarcomas. There is first of all MARINESCO and GOLDSTEIN's myogenic "medullo-epithelioma" of the cerebellum, which could very well be a complex nervous tumor—at the same time medullo-epithelioma and neuro-epithelioma of the cranial crest—included within the cerebellum. Next there are the observations made on rhabdomyomas of nerves (GRATIA, ORLANDI, P. MASSON), whose striated cells come not from myotomes but from constituents of nerves originating from the neural crests" (MASSON, 1938, ¹², p. 31)

SZANTROCH (1938, ¹³) in his studies on the development of the sympathetic nervous system expresses the opinion that one single blastema gives rise to the sympathetic ganglionic cells and the muscles to be innervated through the expansions of these cells, in the digestive and respiratory system and the abdominal blood vessels. More recently KEUNING (1945, ¹⁴) admitted that the vegetative nerve plexus of the intestinal wall was of mesodermic origin. WEBER (1940, ¹⁵) admits that the vegetative neuroblasts along the intestine are at the beginning undistinguishable from pure mesenchyme cells, but, among the anonymous mesenchyme cells, are a great many ectomesenchymatous elements whose migration from the neural crest is indisputable. VAN CAMPENHOUT (1931, ¹⁶) demonstrated by experiments on chicken embryos that no development of intravisceral (digestive) nerve cells could be expected without migration of sympathetic neuroblasts originating from the neural crest. Nerve cells seem to differentiate from mesenchyme in the lungs (BAUMANN, 1940, ¹⁷), again, they may be mesodermic or mesectodermic, although we don't have any hint to the existence of an ectomesenchyme in this particular field.

The same general reasoning applies to the periarterial blastema which we are discussing now. not only does this blastema give rise to modified muscle cells which sometimes take a neuroendocrine appearance, but cells have been described which extend in the arterial wall the nervous networks themselves (CAJAL's interstitial cells, see the recent studies by BOEKE, 1940, ¹⁸, 1943, ¹⁹, 1949, ²⁰), not to speak of their presence in intestinal musculature. The main trouble with these cells is that their nervous nature or "neuroid" quality still rests upon their silver impregnation more than on their specific morphology, their true significance is controversial. Our observations on the arterial wall of Alligator are less open to discussion.

The modified muscle cells of the renal arteries have been compared to the glomic cells described by MASSON and even to the cells of the His-bundle

COMPARATIVE ANATOMY

Both cells are in fact specialized in the elements such as the relationship of the

muscle cells in the chain of events is coherent, whether they secrete an hormone or pass over a nervous impulse, has no bearing on our discussion. The interpretation of our observations seems reasonable in view of the known facts: myocytes of the arterial media become endocrine, and migrate to join neuroepithelial bodies. A sensible way to explain this, is to postulate the presence of ectomesenchymatous cells in the periarterial blastema as we said at the beginning of this discussion.

An extensive review of glomic structures in the sense of MASSON (1938) and specialized arteriovenous anastomoses (1938, 21) would be out of place. These are not purely terms of function (local regulation of BOWEN and MORIN, 1941, 22; FRANKLIN and Mc LACHLIN, 1936, 68 & 69; TRUETA & 21, 1947, 23).

CHAPTER IV

Possible relationship between nervous elements and some aspects of renal pathology

A NEPHROSCLEROSIS

A slow but continuous process of nephrosclerosis decreases the number of glomeruli ever since the first completion of development of the kidney. Later on, in adult life, this process increases in activity and may finally result in gross impairment of renal function, by this time it has become a clinico-pathological entity because its ill effects are obvious.

The picture of renal tissue undergoing sclerosis is very much confused. We have studied it very carefully, and, after checking our observations by comparing them to several descriptions found in the literature, we think we are on the way to the understanding of this problem.

To begin with, derivatives of the ureteral bud do not seem to play any important role in the picture of nephrosclerosis. We are thus left with the tubulo-vascular unit to which we referred previously and which corresponds to the metanephrogenic blastema. The scarring of the glomerulus seems to initiate the whole process. The shrinkage of the glomerular tuft, surrounded later by a fibrotic capsule and finally replaced by it, does not always result from a serious impairment of blood flow through the glomerular arteriole, this is shown by several observations of aglomerular arteries, which are indeed nephronic vessels, the glomerule of which underwent sclerosis although the main channel remained patent. Such observations postulate an intraglomerular mechanism depriving the capillaries of their normal blood supply and producing their collapse. We don't see any intraglomerular nervous penetration, but we know that the capillary channels are embraced and supported by a skeleton of

ROUGET
ter is ob
elements

carp, its action may be compared, although in a more localized fashion, to the function of the muscular intraglomerular vessels of the SELACIIII (BARGMANN 1937,⁶)

At the same time, the tubules do not disappear right away after their glomeruli have been reduced to an afunctional fibrotic mass, indeed they show definite signs of hypertrophy and even increased cellularity (true hyperplasia) which gives the whole picture a tumor like appearance.

Related to the previous point is the fact that the surviving epithelial cells show signs of excretion or secretion, they have intracytoplasmic granules and vacuoles, as active glandular cells do, also masses of an hyaline substance are

enclosed in epithelium lined vesicles comparable to a thyroid like arrangement. Finally, debris are found apparently trapped in a tubular segment without connexion with the collecting system. Several observers

endeavoured to explain the significance of these pictures according to a probable function of the sclerotic kidney: the endocrine secretion of the kidney has very often been referred to in connexion with these aspects. One should not forget that two processes at least may be present and that the masses of secretion products surrounded by epithelial cells may well be remnants of the excretory function of the tubules, whereas the eventually so important endocrine function may not be shown by any striking morphological changes. The process of nephrosclerosis may have two different outcomes: one is

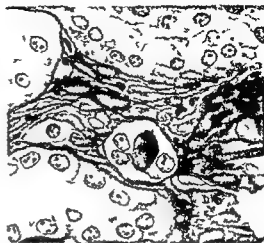

FIG. 38 A tree tubular segment in a nephrosclerosis to show the colloidal substance in the lumen of the little vesicle. Masson's chrome. Drawing of 6 objects.

complete shrinkage of the kidney when atrophy is predominant; the other produces local hypertrophy and results in tumor-like productions, the so-called adenomas, true adenomas and possibly, malignant tumors (see § D).

B THE RENAL NERVES IN NEPHROSCLEROSIS

We have already mentioned the renal nerves and their eventual action on muscular sphincters. Two points are of interest: first, no more than in normal kidneys did we see kidneys; second, as a rule, always

atrophy nor does the silver impregnation reveal any gross pathology (the remarks made p. 7 should however be borne in mind). Sometimes one gets the impression that the nerves increase in number; this should be related to a decrease in the mass of renal parenchyma which dilutes them. Many normal nerves are thus seen in a fibrotic shrinking scar and this might well be kept in mind by physiopathologists (fig. 39).

C THE JUXTAGLOMERULAR COMPLEX IN NEPHROSCLEROSIS

We shall consider the second convoluted tubule with the macula area and the muscle cells of the glomerular arterioles.

1 *The second convoluted tubule*

We have already discriminated between the behavior of the glomerulus, the convoluted tubules with HENLE's loop, and the excretory portion proper. In relation to the object of our study, it is, of course, interesting to try and find out whether the portion of the nephron extending between the glomerulus



FIG. 39 Medullated nerve fiber in a human atrophic kidney, to show the funnels of GOLGI (high magnification) Masson's trichrome

and the "tubuli recti", degenerates uniformly, or if some segments react in a more or less typical way, different from the neighbours

There is some recent evidence that more segments should be individualized in the nephron (on various grounds, morphological and functional) than the classical subdivisions: 1 The first convoluted tubule with a neck, various loops and a terminal straight portion, 2 HENLE's loop with a narrow and broad branch, 3 second convoluted tubule with a "macula densa" and a terminal "pars intermedia". Further subdivisions of this complex are suggested by researches pertaining, for instance, to the appearance and behavior of fat-free

and fat loaded segments, to the shape of cell-borders, to the intensity of athrocytosis, to the capacity of iron storage, etc

Whatever the final picture of the normal adult nephron will be, when the renal tubule undergoes sclerosis it does not react in the same way on its full length. Very good evidence of this has been presented by several investigators and we should like to quote here some results of OLIVER and co workers (1934, ²³, 1950, ²⁴)

The first convoluted tubule (T C I) is subjected to great variations it may undergo atrophy and fatty degeneration, or become dilated, hypertrophic and hyperplastic with an increase in its length and its degree of convolution, between these two possibilities exist all transitional stages and, even more, marked atrophy and marked hypertrophy may be found alternating along the course of a single unit. HEVLE's loop is not the site of hypertrophy or hyperplasia. The second convoluted tubule (T C II) is usually dilated and irregular enclosing in its lumen a coagulum, or fatty or granular "debris", it may also contain crystals (as the loop of HEVLE sometimes does too). At the distal end of T C II, the 'pars intermedia' (connecting tubule or 'Schaltstück') is usually empty and non dilated. A very important point is that the renal unit undergoes fragmentation which is particularly obvious in certain regions "When the deeper layers of the cortex and the outer stripe of the outer zone of the medulla are dissected, among the hypertrophied and hyperplastic terminal spiral portions of the proximal convolution, are found isolated segments of tubule, the external contours and general configuration of which resemble exactly those of the intact enlarged linked spiral. They are obviously interrupted or pinched fragments of this terminal portion of the proximal convolution, for they may be found lying in situ arranged in a linear series, each unit closely following the other" OLIVER & LUEY (1934, p 807)

The abnormal kidney may show glomeruli without connexion with the tubules and, in tubules separated from their glomeruli, tubular segments disconnected from each other, undergoing atrophic, hypertrophic or hyperplastic changes in their epithelium, with a normal, narrowed or enlarged lumen. Cysts may be formed with a colloid like substance "Such vesicles and cysts are of course, functionless and in certain cases may comprise a considerable part of the epithelial-tubular element of the diseased organ" OLIVER & LUEY (1934, p 815). On the contrary tubular hypertrophy and hyperplasia may be related to a compensatory mechanism, the renal epithelium taking over some functions of the glomerulus as in the aglomerular kidney of lower vertebrates. This phenomenon should be kept in mind while trying to understand such changes as described by SELYE and STOVE in the so called endocrine kidney of rats (1946, ²⁵). The changes occurring at the level of T C II, with particular reference to its terminal portion, were the main object of our study. The absence of spectacular cellular reaction may be due to either a

disposition of vascularization protecting this area from the full impact of blood non-purified by a preliminary filtration through the glomerulus (this blood being partly purified by the compensating T C I), or by a special function of this segment which would not take up toxic constituents from the blood. The latter hypothesis which suggests a special metabolism of this segment is supported by observations of elective lesions, in such cases as localized nephritis and crush-syndrome. Both mechanisms may be involved. Wherever the true explanation lies, the epithelium of T C II remains fairly normal in nephrosclerosis and when other sections of the tubule eventually degenerate and disappear, the second convoluted tubule generally survives.

Though its epithelium does not undergo the changes quoted above, it is nevertheless subject to cytological modifications. It should be remembered here that the T C II, particularly in its terminal portion is not homogeneous. Several observers pointed out that the epithelium of the T C II shows two types of cells, dark ones and clear ones. One might suggest that these two types are basically similar, and represent only different stages of activity, but this does not lessen the importance of the difference which may be very striking indeed. As said previously such a difference is more pronounced in the macular area. The chief features of that heterogeneity were described in a previous chapter but we want to add here some more information.

WIGERT and EABERG (1903,⁷⁰⁶) demonstrated the existence, in the renal epithelium of the frog, of two different cellular types: dark principal cells with a narrow base and a broad upper extremity, and clear intermediate cells nested in the alveoli formed by the dark ones, with an expansion of the lumen in their own cytoplasm.

With DA FANO's silver staining technique, OKKELS (1929,⁷¹) demonstrated in a series of animals (rabbit, dog, rat, pigeon, frog) renal cells characterized by their affinity for the silver, and bulging into the lumen of the tubule. FEYRTER (1940,⁶⁴, 1943,⁶⁵) made a similar observation and extended it to other groups of cells found in the vicinity of the T C II. These cells would be similar to the "Schaltzellen" (SCHACHOWA) which are the darker cells found in the end segment of the nephron extending under the base of the nearby clear cells, with their own broad base.

When the nephron disintegrates, the end segment and especially the macular segment survive thus for a long time. The study of a series of human kidneys undergoing sclerosis established this fact. Practically always nephrons can be found degenerating in otherwise healthy looking adult kidneys and portions of nephrons surviving between the normal tubules may account for these epithelial masses or vesicles eventually found scattered throughout the kidney. Other explanations may account for the presence of such structures: one is their differentiation from embryonic cells of the renal stroma, much in the same way as LEYDIG-cells do in the testicle, but our studies of histogenesis of the

kidney never provided us with any evidence to support this hypothesis, another one assumes their origin to be in the wall of the arterioles which would be more or less the same hypothesis as the previous one (see p 71), another hypothesis still sees their origin in detached appendages and diverticula of the renal tubule itself (PETER, 1907,¹³⁷, FEYRTER, 1940,⁶⁴, 1943,⁶⁵), here again, the



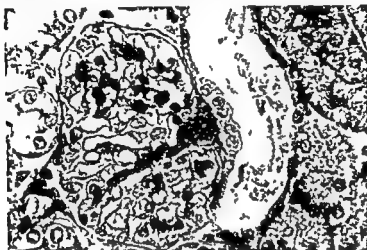

histogenesis of the nephron does not give much support to this hypothesis, unless one admits that these appendages do not appear clearly before the adult stage, at what time they may as well be considered as a first symptom of the hyperplastic reaction mentioned previously. This relationship to the ageing of the nephron and its eventual breaking down seems thus to be probable. Whatever their origin is, the most conspicuous of these islets resemble closely the T C II and

FEYRTER also de
droplets and va

itself, he thought that these islets were a diffuse endocrine organ of the same nature as the cortex of the suprarenal. These islets are obviously the same as the cell masses described previously by BECHER (1936,⁹, 1937,¹¹, 1949,¹), in the vicinity of the vascular pole of the glomerulus, although BECHER thought that these cells were more similar to the medulla of the suprarenal. To sum up we believe that these cells are mainly derivatives of the T C II and an expression of a slow process of breaking down increasing in intensity as time goes on.

The segmental survival of the nephron is quite typical in the macular area. This has been noticed by GOORMAGHTIGH and the conclusions of our observations are in complete agreement with his, in cases of polycystic kidney and renal atrophy the few tubular remainders scattered through a fibrous mass had often the structure of the heterogenous macular segment, showing thus its definite tendency to survive while the rest of the kidney disappeared. We made the same observation in the extratumoral zone of the renal parenchyme, in a mixed tumor of the kidney to which we shall refer later on.

These two last cases are good illustrations of what may happen in nephrosclerosis. Of course if nephrosclerosis is bilateral, the patient will die before ultimate stages of fibrotic scarring occur, but unilateral cases give us the opportunity to observe a disease of long standing. On the other hand the proliferative activity of the hypertrophic stage may increase and give rise to benign tumors (adenomas) and eventually malignant tumors (renal cell carcinomas).

2 *The muscle cells of the glomerular arterioles*

We have already said a word about the origin of the aglomerular arteries and their relationship to a shrunk glomerular tuft. A glomerular artery may also disintegrate the same way as any tied off artery does when no collateral channels

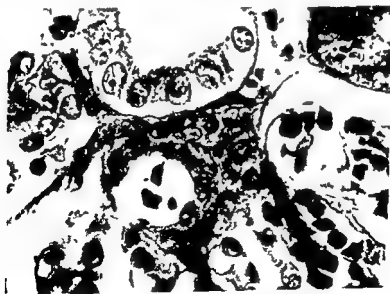

FIG. 41 In the kidney of a dog the juxtaglomerular complex is represented by a macular segment of T.C. II (above) and a pseudo-Meisnerian corpuscle (below) this corpuscle belongs to the walls of the afferent and efferent arterioles where they give off their branches to the glomerular tuft. MASSON'S trichrome

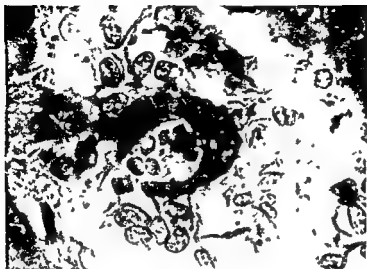

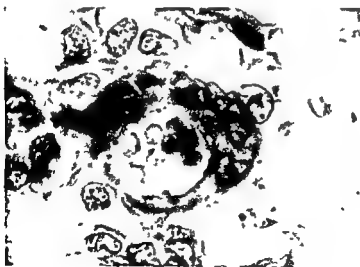

FIGURE 1. (a) and (b) show the same field of view as in Figure 2, but at a lower magnification.

FIGURE 2. (a) and (b) show the same field of view as in Figure 1, but at a higher magnification.

FIGURE 3. (a) and (b) show the same field of view as in Figure 1, but at a higher magnification.

FIGURE 4. (a) and (b) show the same field of view as in Figure 1, but at a higher magnification.

FIGURE 5. (a) and (b) show the same field of view as in Figure 1, but at a higher magnification.

FIGURE 6. (a) and (b) show the same field of view as in Figure 1, but at a higher magnification.

FIGURE 7. (a) and (b) show the same field of view as in Figure 1, but at a higher magnification.

FIGURE 8. (a) and (b) show the same field of view as in Figure 1, but at a higher magnification.

FIGURE 9. (a) and (b) show the same field of view as in Figure 1, but at a higher magnification.

FIGURE 10. (a) and (b) show the same field of view as in Figure 1, but at a higher magnification.

develop But nowadays it is impossible to sum up so briefly the situation RUYTER (1925,¹⁶⁷) was the first to describe, with some details, the modified muscle cells of the media of the preglomerular arterioles in several animals they were epithelioid and characterized by the presence of granules staining black with iron hematoxylin, remaining unstained by the dyes for lipoids and glycogen, but being well stained by VAN GIESON's technique after mitochondrial fixation Sometimes these granular cells contain myofibrils, proving their muscular nature Similar findings in the human kidney were described by OBERLING (1927,¹⁴⁷, 1944,^{148, 149})

Since then several people have published the results of their researches on this subject Modified muscle cells were described by OKKELS in the mesonephros of the frog (1929,¹³²)

GOORMAGHTIGH (1932,⁷⁶ to 1944,⁷⁸) made similar observations on the kidneys of human beings and a cat He mentioned the relationship of the modified cells with nervous fibers and gave a description of a "pseudo-corpusele of MEISSNER" buried in the angle of the afferent and efferent artery, this "pseudo-corpusele of MEISSNER" has unfortunately been the source of much confusion, although it was said to be composed of more or less spindle-shaped cells resembling the SCHWANN cells, piled up in the corner of the vascular root of the glomerulus Such an appearance is not unfrequently seen, but after observing it closely, times and again, we were absolutely unable to detect anything suggesting the nervous nature of this structure, on the contrary, it very closely resembles these micromuscular bundles that we observed along renal vessels of the carp Such micromuscular bundles exist also around the ampulla at the origin of the glomerular loops, a fact mentioned also by GOORMAGHTIGH (1941,⁷⁷) This author calls the complex "segment neuro-myo arteriel" and suggests that it would act as a sensory zone from where vasomotor reflexes would originate regulating the blood flow through the glomerulus

ZIMMERMAN (1933,²¹²) who was one of the authors who first described the macula densa, described also a "polkissen" which really seems to be the same thing as the modified muscle cells [see also HERINGA & RUYTER (1933,⁹⁶), MATHIS (1934,³⁴), MONSERRAT (1934,¹³⁵), KAUFMANN, 1940,¹⁰⁹]

BECHLER (1936,⁹, 1937,¹⁰, 1949,¹²) found the modified muscle cells too, but his main interest was focused on small islets of clear epithelial cells in the vicinity of the afferent arteriole he thought these islets were endocrine, similar to the medulla of the suprarenal and secreting an hormone which produces the congestion of the modified muscle cells of the arteriole He did not believe that these islets were deriving from the tubules themselves, he stated that these islets had not been described before except by GOORMAGHTIGH who called them "pseudo-corpusele of MEISSNER" not realizing their real nature

CLARA (1936,²⁶), (1938,²⁷) described also the modified muscle cells, the neighbouring epithelial islets and, in the hilum of the glomerulus, a sphincter of small smooth muscle cells. APPELT made similar statements (1939,³)

More is to be said about the modified muscle cells of the media. Although some pathologists believe that the epithelioid cells are a degenerative form, without function, of arteriolar myocytes, a large number think that they probably have a function related to the blood flow through the glomerulus, but how this works out is a matter for conjecture. For some authors these cells represent the most peripheral link of a sensory mechanism such as in the glomic structures and are the origin of the afferent pathway of a reflex arch. Some other observers think that these cells are apt to become oedematous and occlude the lumen of the afferent artery (QUELLZELLEN).

Finally, GOORNAIGHTIGH made an interesting contribution to this problem, he reproduced GOLDBLATT's experiment on several animals and noticed with the onset of hypertension an hypertrophy and hyperplasia of the smooth muscle cells. His observations suggested that the modified muscle cells are taking a definite secretory appearance. He thus concluded that the hypertensive hormone was secreted by the modified muscle cells which he called CMA = "cellules musculaires afibrillaires".

Several investigators undertook to verify this hypothesis by experiments on animals, or by observations of normal human kidneys and kidneys of patients suffering from high blood pressure. Examples of such researches will be found in the papers by GRAEF (1940,⁸, 1943,²⁸), GRAEF and PROSSAUER (1945,²⁹), DUNHUE and CANDOV (1940,³⁰), DUNHUE (1941,³¹, 1946,^{32,33}), KALFMAN (1941,¹⁰, 1942,³⁴), Mc MANUS (1942,³⁵, etc.), FRIEDMAN and KAPLAN (1942,³⁶, 1943,³⁷), FRIEDMAN, KAPLAN and WILLIAMS (1942,³⁸), OBERLING (1944,^{39,40}), SCHLOSS (1945,⁴¹, 1946,⁴², 1947,⁴³, 1948,⁴⁴), DE MUYLDER (1946,⁴⁵), DFFS PREZ (1948,⁴⁶), DIVA, BERNASCONI and MARTUZZI (1950,⁴⁷), etc.

The complexity of the problem will be appreciated by taking into account the hypertrophy of the modified myocytes after bilateral sino-carotid denervation resulting in high blood pressure (ELAUT, 1934,⁴⁸), or by the administration of adrenotropic hormone or desoxycorticosterone (DOUGHERTY, 1948,⁴⁹).

For the time being it is very difficult to decide which hypothesis is the right one, and whether the CMA might not have several functions altogether. These cells are undoubtedly present in nephrosclerotic kidneys but it is difficult to decide whether their number is significantly increased even in some cases with definite high blood pressure.

To sum up this section on nephrosclerosis, we shall say that the glomerular hilum shows various structures, forming part of a juxtaglomerular complex, some of them getting conspicuous only through senescence.

THE NERVE SUPPLY TO THE KIDNEY

- 1 The afferent artery with normal smooth myocytes and modified epithelioid muscle cells
- 2 The efferent artery, the structure of which may approach that of the afferent artery
- 3 A micromuscular sphincter at the inlet of the glomerular tuft
- 4 Nerve fibers running along the arteries and crossing the space between the base of the macula densa and the vascular root of the glomerulus
- 5 The macula densa of the TC II
- 6 Free epithelial islets, deriving apparently from the TC II

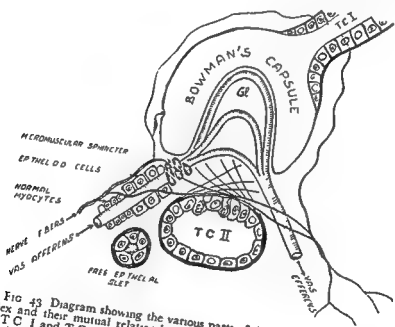

FIG 43 Diagram showing the various parts of the juxtaglomerular complex and their mutual relationship
 TC I and TC II stand for first and second convoluted tubule respectively
 The disappearance of the elastica interna where the epithelioid cells are present has not been shown to avoid confusing the picture

The next chapter will possibly enable us to go further and see whether there may be a relationship between 5 and 6, and the nervous system

D NEOPLASTIC PROCESSES IN THE KIDNEY AND NEUROGENESIS
 HYPERTROPHY and hyperplasia accompany nephrosclerosis, mimicking thus closely hepatic cirrhosis In the same way as regeneration in cirrhosis produces adenoma-like structures, pictures are present in the nephrosclerotic kidney suggesting the production of renal adenomas True renal adenomas may also

be found, and their growth may produce in the surrounding tubules nephrosclerotic changes. The question whether true adenomas surrounded by nephrosclerosis, and nephrosclerosis producing adenomatous pictures are closely linked, is open to discussion. The relationship between true or pseudo-adenomas on one side, and malignant tumors of the kidney on the other side is also a matter of much disagreement. Large series of cases, studied from that point of view, were published without presenting any clearcut evidence, however the general trend seems to be that an hyperplastic reaction may give rise to true adenomas and that true adenomas may undergo malignant changes, although adenomas may be found in normal looking kidneys and large adenomatous masses may be present without showing any malignant transformation.

All this, of course, concerns only the tumors arising from the nephron itself, exclusive of the collecting system (renal cell growth or metanephroma). They present various aspects and the pathologists experiences a lot of trouble in trying to classify some of them.

The possible relationship between free epithelial islets and hypernephroma should be closely investigated. The following pages will show us that the typical hypernephroma is probably a well characterized, highly differentiated renal tumor. We know that three types of cells are set free in the kidney to form adenoma-like structures: TC II cells, macular cells and modified muscle cells, they become endocrine-like and foamy, lying on capillaries, which is a structure of hypernephroma.

We recently studied what we think is an interesting tumor, from various view points. It gives valuable information on the potentialities of renal tissue and the various ways these potentialities may become apparent.

A clinical diagnosis of WILMS tumor was made in a young boy. The left renal region was submitted to X-Ray therapy to reduce the size of the tumor. Operation was postponed because of pulmonary infection, but after a while it was felt that a nephrectomy should be performed notwithstanding residual pulmonary disease because the tumor was increasing in size. A left kidney was thus removed with a tumor like a goose-egg in its inferior pole.

The microscopical findings appeared unusual and a thorough study of the specimen was made, with various histological techniques on several hundreds of sections.

A basic feature was the presence of a very young blastema of sarcomatous appearance. This blastema may be completely undifferentiated and give rise to a highly malignant sarcoma, with many atypical cell divisions, it is also linked by every intermediate stage to more differentiated areas of various types: fibrosarcoma, myosarcoma, leiomyosarcoma and rhabdomyosarcoma, it shows areas of cartilaginous differentiation and even suggests the evolution into osteosarcoma.

THE NERVE SUPPLY TO THE KIDNEY

It forms embryonic renal tubules, typical of WILMS-tumor. Although we studied several such tumors in order to find neurogenesis, the present case is the first one in which we discovered an important nervous proliferation related to tubular formation. The appearance of neuroblasts in the tumor fulfills the requirements recalled in a previous chapter on technique (see p 2) the neuro fibrils are stained red by MASSON's trichromic stain whereas the connective fibers stain blue with anilin blue, they are yellow after VAN GIESON's staining when collagen fibers are red, they are impregnated by ROGERS' silver technique and remain unaffected by FOOT's silver impregnation of reticulin. Their morphology is similar to their structure in typical nervous system. Such neuroblasts differentiate from a common blastema giving rise to tubular sketches to which they are linked by many transitional stages.

The tumor itself arises from the kidney in which neoplastic degeneration is seen. It is not our purpose here to deal at full length with other particulars of this tumor, such as the relationship between various parts of the normal nephron and neoplastic disease. The presence of hypernephroid tissue related to the above mentioned structures is of great interest for the discussion to follow.

Interpretation of these facts is insecure if one does not admit that the renal blastema contains neurogenic elements. The existence of a lumbar ectomesenchyme arising from the neural crest and contributing to the formation of the renal blastema is the logical way to explain this.¹ So far we are in complete agreement with the facts described by MASSON (1938,¹³). MASSON thus recalled the existence of nervous elements in certain embryonal adenosarcomas of the kidney and showed that the neuroblasts were closely linked to the embryonal renal cells, this led him to admit the contribution of the neural crest to the renal blastema. The ectomesenchyme is capable of producing a great many tissues such as connective tissue, cartilage and muscle, as usual mesodermic mesenchyme does.

Hypernephroid tissue being present in a tumor with neurogenesis and being morphologically related to it, we wondered whether the ectomesenchyme would not afford a solution to the problem of the hypernephroma. In other words, would not the ectomesenchymatous origin of renal hypernephroma clarify this whole field of research?

It should be noted here that PICK (1927,¹⁴) described an unusual renal tumor, a peripheral hypernephroid growth surrounding a gangliocytoma. In his opinion, this was a combined neoplasm, a typical hypernephroma arising from a "Struma aberrans suprarenalis renis" (GRAWITZ, 1883,¹⁵), from both elements of the ectopic suprarenal rest, "Nebennebennierchen", the cortex

¹ Unless one admits that there is no specificity in the production of nervous tissue (see the historical survey of the development of the sympathetic nervous system by VAN CAMPENHOUT 1930-1991)

and the medulla For him this was a capital sign in favor of Grawitz' theory, because neither chromaffin tissue, neither sympathetic ganglia are present in the kidneys "Da in der Niere weder chromaffines Gewebe noch sympathische Ganglien vorkommen, bleibe dann als wahrscheinlichster, man kann wohl sagen, einzig möglicher Schluss nur der auf die hypernephrogene Natur der

FIG. 44 Human semi-lunar ganglion showing a nest of paraganglionic cells in the midst of typical nerve cells (compare with the tumor in Pick's case referred to in the text) MASON'S trichrome

gesamten Blütbildung und damit im besonderen also auf die hypernephrogene Natur der hypernephroiden Geschwulstanteile "

We know that nerve cells may exist in the kidneys although they are scarce, we have indications of the existence of paraganglionic cells in close relationship to renal tissue The gangliocytoma in Pick's tumor may thus be from renal origin, and the hypernephroid growth may be of the same origin too But we do not even need the existence of true nervous and paraganglionic capsules The given normal kidney to explain the local origin of such growth The renal adenocarcinoma produces sketchy nephrons and sympathogonic capsules The tumor described by Pick may well be a true renal tumor arising from one mesectodermic blastema giving rise to ganglionic cells and hypernephroid tissue as in our above mentioned case In Pick's case the ganglion cells are seen budding in the hypernephroid tissue and the two get very intimately fused We

THE NERVE SUPPLY TO THE KIDNEY

publish again a photomicrograph of paraganglionic tissue enclosed in a sympathetic ganglion (a state of affairs which is not too unfrequent), the neuroectodermic origin of both elements is fairly evident from the embryological viewpoint. The similarity between this picture and the one published by Pick is striking. If we believe that some hypernephroid tumors associated with neurogenesis are produced by a same blastema, potentially nervous and nephrogenous, we are able to explain a great many observations, as we pointed out a few years ago.

This hypothesis is supported by early embryonic studies showing a mesenchymatous transformation of the peripheral cells of the lumbar ganglionic crest in the presumptive renal area. Histogenesis and histology of the kidney show the existence of a juxtaglomerular complex where modified muscle cells and modified tubular cells are in close relationship to nerves. The modified muscle cells get the structure of endocrine, paraganglionic cells and this assumption is borne out very clearly by observations of comparative anatomy (epithelioneural complexes). The modified tubular cells assume the appearance of a neuro-epithelium of a sensory type. Neurogenesis in renal tumors is another expression of the "neurility" of the renal blastema.

When the renal blastema undergoes neoplastic degeneration its possibilities are manifold. It may produce more or less typical renal structures, renal cell carcinomas with or without tubule or gland formation, it may also produce various neural crest derivatives, connective tissue, cartilage, bone, muscle, sympathoblasts and their derivatives and neuro endocrine cells (see p. 12). Such a view would unify the problem of renal tumors, including the ever varying aspects of "hypernephromata" from renal-like structures to endocrine structures.¹ The fact that these endocrine structures may mimic adrenocortical morphology is not a difficulty as there are reasons to believe that parts of the cortex of the suprarenal may arise from an ectomesenchyme as happens with the kidney.

This leads us to consider another aspect of the same problem. If the "neurility" of the renal blastema is supported by the neural crest derivatives, is the neuroectodermic contribution to the lumbar mesenchyme (ectomesenchyme or neuroectoderm) exclusive to the kidney and renal area or does it show up somewhere else? The renal area proper is but a section of the urogenital fold which should be investigated thoroughly. If in the course of our investigations we find that the renal area is but a part of the whole field where neuroectoblastic material forms ectomesenchyme and endocrine cells, our hypothesis would gain strong support.

¹ The word "hypernephroma".

neph Hyper
adenoma
nephroma
that there

Neurality is present in the gonads. As VAN CAMPENHOUT points out in a recent view of the subject (1949, ¹⁰⁰), the testes have the usual nerve supply and epithelioneural bodies. These are of interest. BERGER (1923, ⁹) was the first one to recognize the interstitial nature of what he called "sympathicotrophic" cells, these being true LEYDIG-cells. It is not our purpose to discuss the whole problem of the sympathicotrophic cells, let it suffice to recall their existence in the testicle, in the ovary, and in the vicinity of the gonads of various mammals, their close resemblance to paraganglionic cells although they lack chromaffinity and argentaffinity (VAN CAMPENHOUT), the fact that they seem to be born on the spot mixed up with nerve fibers or ~~to~~ invade nervous bundles later on. Where do these special cells exactly come from? The apparently conflicting opinions of DE WINIWARTER (1910, ⁹) and BERGER (1945, ⁹) seem to support the observations made by VAN CAMPENHOUT this author (1917, ⁹⁶) demonstrated in a series of human embryos the presence of argentaffine cells in the nerves and ganglia near the testicle and the ovary up to the 10 cm stage, from this stage on, up to the 19 cm stage for the ovary, and 22 cm stage for the testis, the nerves do not show anything but fibers and Schwann as well as endoneural cells. Later on cells make their appearance inside the hilar nerves and become similar to the interstitial cells proper of the testis and the ovary such cells may well develop from the neurectoderm giving rise to the nerve sheath, the cells born in the gland itself (DE WINIWARTER & SAINVOY, 1909, for the ovary) arise from young mesenchyme cells of the stroma much in the same way as the epitheloid cells of the primary arterial wall make their appearance in the kidney.

In a study of the testis in infancy and childhood, GRUENWALD (1946, ⁹⁹) remarked, when many interstitial cells disappeared shortly after birth, the presence of cell forms which may be stages by which they are transformed into connective tissue cells.

As it seems to happen with the kidney, do neoplastic processes tell us anything about the nature of these cells? The whole subject of tumors in testes and ovaries is terribly confusing. The LEYDIG-cell tumors are not usually difficult to recognize, typical malignant tumors are very scarce (MASSON, 1913, ⁹⁵), typical benign tumors are more frequent. It appears from a review of the literature that some LEYDIG-cell tumors were labelled hypernephroma. As a matter of fact corticosterrenal rests or nests may be found in the vicinity of the gonads (SCHILLER, 1942, ⁹⁸, O'CROWLEY & RUSH, 1913, ⁹⁷, HARVEY, 1917, ⁹⁸, VAN CAMPENHOUT, 1947, ⁹⁶ etc). On the other hand LEYDIG-cells may be found elsewhere than in the normally located testes and ovaries (NIBBIE, 1934, ⁹⁴, NELSON, 1938, ⁹¹ and so forth). This led INYFS (1942, ¹⁰³) to the following conclusions, discussing neoplastic diseases of the testis in animals. As is the case of true tumours of man, the cells of the benign tumour of the calf included in the present series show such a striking resemblance to

of chromaffin cells in the inner part of the suprarenal (the medullary) A thorough study of embryology (GRUENWALD 1942, ⁸) shows a stage of anonymous mesenchyme between the coelomic proliferation of cords and the final differentiation of the cortex This may be the stage when ectomesenchymatous elements get mixed up with the purely mesodermic anlage as would happen with gonads

The bulk of information we have seems to make our hypothesis worth investigating thoroughly It may clarify greatly not only the embryology, histology and pathology of the lumbar area but also many problems of function It is an extended and more comprehensive version of the conclusion expressed by APRIZ (1943) after a comparative study of renal and suprarenal tumors Die Gemeinsamkeiten beider Geschwulstformen werden am besten verstanden lich wenn man eine gemeinsame Abstammung von Mesothel als Bildungsmaterial des Nierenblastems und der Nebennierenrinden anlage annimmt He reached this conclusion after finally remarking the unduly high frequency of GRAWITZ tumors in LINDAU'S disease and tuberosus sclerosis the bulk of his evidence pointed to a dysontogenic origin of GRAWITZ tumors but not due to embryonic inclusions in the sense of COHNHEIM

CHAPTER V

Significance of the nervous constituent of the kidney

THUSFAR we have mostly described morphological findings concerning the intrarenal neurogenic elements. We shall try to elucidate their possible significance by comparing them to data provided by physiology and experimental pathology. Summing up the various observations we are impressed by the special significance of the juxtaglomerular apparatus. Our first conclusion however is that the kidney is closely linked to nervous elements; it has a definite characteristic of "neurality."

Such "neurality" is shown all over the organ by the extensive nerve supply to the vessels without which vessels the nephron is meaningless, in the kidney the vessels have particular importance because of the excretory function proper to this organ. On the background of generalized "neurality" two localized structures stand out: 1. the intravenous nerve endings, 2. the juxtaglomerular apparatus. As intravenous nerve endings seem to disappear after birth, and as the juxtaglomerular apparatus seems to acquire its extreme differentiation after birth, one wonders if these two structures are not complementary elements of a regulatory mechanism. The analysis of each structure

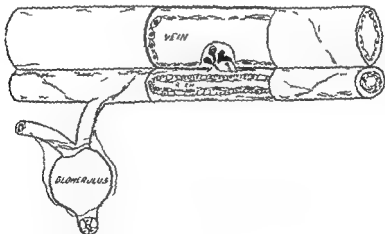

FIG. 45. Semi diagrammatic drawing to emphasize the relationship between the intravenous nerve endings, the perivascular plexus and a glomerulus. Newborn mouse. Silver impregnation.

seems to support this hypothesis. In a previous discussion of the possible meaning of intravenous nerve endings, we reached the conclusion that they

could not be anything but sensory organs reacting to the modifications of the blood flow and the chemical changes in the blood. They would initiate reflex actions regulating the blood supply to the nephron, the effectors being the muscles of the vascular walls. The analysis of the juxtaglomerular apparatus is more difficult. If we first confine ourselves to the macula densa, we may point

ALLIGATOR



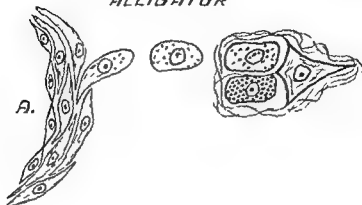

MOUSE

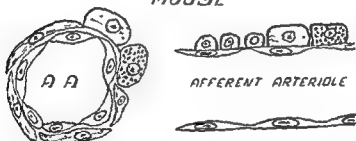

FIG. 46 A diagrammatic comparison between the changes occurring in the myocytes of the arterial media in the hilum of the kidney of the alligator and along the afferent arteriole of the mouse

out that it is a nearly constant feature in the periphery of the cortex. It is always located in the same place in the wall of the T.C. II, affixed to the vascular pole of the glomerulus. It is in very close connection with the urine (diverticula of the lumen) and the underlying structures (opening up of the basal reticular meshwork), for all we know it is quite similar to a sensory epithelium and the nerves running along its basis supply the wall of the glomerular arterioles. It

seems thus probable that it initiates short reflex actions by influencing the arteriolar walls, acting more or less like the intravenous nerve endings found at the earlier stages. This possibility is emphasized by the definite local modifications of the arteriolar walls suggesting a special function of the modified muscle cells (*epithelioid cells* and *micromuscular sphincter*). The epithelioid cells have an endocrine appearance, previous investigations (alligator) suggest that they belong to the neuro-endocrine group, they thus provide a mechanism for changes in the glomerular vascular bed. Such changes as vascular constriction of long duration may lead to nephrosclerosis.

Before reaching a nephrosclerotic stage, the kidney adapts its function to the needs of the whole organism. It reacts to humoral and nervous stimuli or both, and its reaction is immediate. We do not intend to review the renal physiology and physiopathology from the viewpoint of the nerve supply to the kidney. We shall briefly mention HAMBURGER's monograph (1936,⁶¹) on "Physiology of renal innervation". A review of the literature, and personal experimental researches, lead this author to deny the existence of any secretory nerves: the various reactions to interference with the nervous system are readily understood by purely vasomotor changes, some of these vasomotor changes, though, appear difficult to explain, such as difference in behavior of renal arteries on one hand, and arterioles and capillaries on the other hand, certain cases of anuria or oliguria, uremia, and high blood pressure, which are less mysterious to day. The influence of the nervous system on renal pathology, which is secondary in HAMBURGER's study, is the main subject of the monograph by REILLY and co-workers (1942,⁶²), these authors succeeded in reproducing a large field of human pathology by their experiments of acute and chronic irritation of the renal nerves, they induced chronic glomerulo-nephritis with hematuria, uremia and high blood pressure leading to final nephrosclerosis. TRUETA and co-workers (1947,⁶³) made a refined study of renal circulation which taught us the mechanism of the medullary shunt of renal blood and the direct bearing of nervous action on this shunt by way of the splanchnic nerves. VAN GELDEREN (1949,⁶⁴) studied the physiology of kidney innervation on patients submitted to splanchnicectomy or enervation of the kidney. He does not present a conclusive evidence of the existence of proper tubular nerves.

The extended conception of a neurogenic contribution to the kidney fits well in the picture and the notion of a juxtaglomerular regulating mechanism proves useful. The way the glomerulus shuts off or opens may explain clinical pathology, a good example of this is the problem of renal hypertension. The bearing of this reaction on the onset of high blood pressure is open to discussion. We must consider a few points.

1. The juxtaglomerular complex is usually more developed in the peripheral part of the renal cortex, than in its deep layers.

2 TRUETA and his co workers have shown that by a reflex action, ischemia of the outer layers of the renal cortex may be produced. The reflex vasoconstriction seems thus more severe where the juxtaglomerular complexes are more developed, which is in keeping with the view that these structures are reflex centers regulating the circulation through the glomeruli.

3 TRUETA's experiments were made in an attempt to reproduce the "crush syndrome" in which there is anuria and high blood pressure.

4 Ischemia of the kidney produces high blood pressure {GOLDBLATT & ROU (1934, " & sq)}

Thus reflex ischemia of the renal cortex may well be the cause of high blood

be of endocrine origin (experiments with transplanted kidneys, isolation of renin, angiotonin, etc.)

The question immediately arises, where does the hypertensive hormone come from? We have no definite answer to this question yet. Two possibilities are open.

1 The epithelioid cells of the arteriolar media (GOORMAGHTIGH),

2 Epithelial cells from the nephron, either in the normal nephron, or in the so called BECHER, FEYRTER, PETER cells (free islet cells).

Morphological studies show no fundamental difference between the islet cells and some normal tubular cells. Modified muscle cells and tubuloid cells have both been supposed to secrete an hormone modifying the tonus of the vascular walls. Whichever of these cells are endocrine, one supposes that under conditions of abnormal stimulation they secrete an excess of vasoconstricting hormone, thus producing a generalized high blood pressure (*in the acute phase*).

Moreover are the tubular cells and epithelioid cells so different?

1 The muscular coat of the glomerular arterioles arises from the loose mesenchyme from which the S shaped tubular sketch also differentiates. This mesenchymatous appearance, of course, may be a known mask put on different cells.

■ The early muscular coat is epithelioid.

3 It may become granular and secretory like.

4 Smooth muscle cells of the media may bud and produce paraganglionic like structures which are closely related to nerves in epithelioneural bodies. On the other hand we know the neurogenic potentiality of the nephronicanlage.

After all the tubular cells of the macular segment and the epithelioid cells of the juxtaglomerular arteriole may both arise from an ectomesenchyme, and both secrete one or several hormones regulating the blood flow through the

glomeruli. An exhaustive discussion of this subject would lead us much too far, and is beyond the scope of our work.

The endocrine secretion does not explain the renal hypertension of long standing, although it explains the acute one, such as in eclampsia or nephritis (scarlet fever, etc.) The removal of ischemic kidneys after a certain lapse of time does not cure hypertension, the mechanism of which seems different. Knowing the extensive innervation of the blood vessels of the kidney, we wondered if these vascular walls were not sensitive areas, like the carotid sinus and aortic areas regulating the blood pressure. In the cardio-aortic and carotidal zones, a local decrease in blood pressure, initiates a reflex by which the inhibition of the centers in the brain stem is lessened and the systemic blood pressure elevated. The reverse is also true, a local increase in blood pressure in the cardio-aortic and carotidal zones, stimulates the depressor nerves, increases the inhibition of the centers, and decreases the systemic blood pressure. The complete section of the depressor nerves produces a permanent high blood pressure. In the kidney, the narrowing of the renal artery decreases the blood pressure in the renal vascular bed and is followed by high blood pressure. We do not know the effect of increasing the blood pressure in the renal vascular bed. On the other hand, we know that in parabiotic twin rats, a bilateral nephrectomy in one of the twins produces a high blood pressure in that twin exclusively, this postulates a non humoral mechanism and a purely nervous action.

"The effect of denervation of the kidneys on systemic blood pressure seems to amount to nothing."

"High blood pressure may be produced by narrowing the renal artery of a denervated or transplanted kidney."

These two propositions seem to ruin the comparison between the depressor areas and the renal area. The second proposition, as a matter of fact, does not exclude the existence of renal depressor nerves, the existence of an endocrine activity is demonstrated now, and if two mechanisms exist, it seems that the endocrine one is working in this case, the nerves being disconnected. So we are left with the first objection. Let us assume for the sake of argument that we have renal pressosensitive areas, working in the same way as the cardio aortic and carotidal zones. What would one expect from a complete denervation of both kidneys? No depressor impulses will reach the centers from the renal areas and the blood pressure should be elevated. But, at the same time, if still powerful impulses arise from the juxta-cardiac zones the vasomotor centers are maintained at a low level of action. The problem is thus a question of deciding which are the most powerful impulses. If the cardio-aortic and sino carotidal ones are the most powerful, the negative result of denervation of the kidney is well explained, but if this is the case how can one explain the hypertensive effect of

prolonged ischemia of the kidney. Two points must be taken into view:

1. Ischemia produces first endocrine hypertension, and the hormone may also modify the reactivity of the centers, which may become regulated to high
2. Ischemia, and low intrarenal blood pressure, produces a continuous decrease of the inhibitor impulses from the kidney, thus slowly upsetting the

is established, the kidneys may be removed without relieving the disease of the central vasomotor areas. The experiment on parabiotic twins excludes an hormonal factor and postulates the existence in the kidney of some sort of a sensory zone producing depressor effects: the onset of high blood pressure makes one wonder what the activity of the juxta cardiac depressor nerves may be in this case, the only possible answer being that they are overwhelmed by the pressor demand arising from the renal area.

HEYMANS and BOUCKAERT (1939 ²⁹) studied experimental high blood pressure from both viewpoints of renal ischemia and exclusion of cardio aortic and sino carotid nerves. Their very interesting results may be summarized as follows:

1. Section of cardio aortic and sino carotid nerves which by reflex tonus action keep the blood pressure at a moderate level, initiates a severe hypertension of long duration by a neurogenic, sympathetic mechanism.
2. The kidney is apt to secrete in the circulating blood a vasoconstrictive substance which *at the same time, lessens the tonus* of the nerves depressing the blood pressure: it thus produces a high blood pressure.
3. A. By total sympathectomy (except of the kidneys and suprarenals) the not disconnected sympathetic is hyperstimulated but does not produce high blood pressure.
- B. Section of cardio aortic and sino carotid nerves in this case lets loose progressive hypertension of long duration although it is completely ineffective in totally sympathectomized dogs.
- C. Renal sympathectomy exclusively reduces blood pressure to normal levels.

We are thus faced with a high blood pressure of an exclusively neurogenic and renal origin (vasospastic) although it is necessarily humoral in its peripheral mechanism after an extensive sympathectomy. In relation to the previous discussion it is interesting to note that the depressor nerves as such (carotid and cardio aortic) may become hypotonic under the influence of renal ischemia: renal ischemia thus activates hypertensive reflexes (BOUCKAERT, FLAUT & HEYMANS 1937 ³).

To sum up the function of the juxtaglomerular apparatus, one

The modified muscle cells have an endocrine appearance and are the suprarenal like cells found in the hilum of the kidney. They may secrete a vascular hormone for the glomerular tuft, an hypersecretion of this followed by the flooding of the general circulation by it, followed by vasoconstriction and hypertension. The secretion of this hormone may be regulated in various ways: some characteristics of the blood flowing through the tuft may be adequate stimuli; the nerves of the arteriolar wall may influence the modified cells; reacting to stimuli arising in the kidney itself (short reflexes from the macular area, for instance) or outside the kidney (long reflexes from splanchnic nerves). The endocrine substance would act on the modified cells and other contractile cells present in their vicinity. A prolonged vasoconstriction will bring the degeneration of the glomerular tuft and the glomerular vessel as such. It should be emphasized that in a normal functioning kidney the role of the macula densa is very important in adapting the circulation through the nephron to the composition of urine (this may be effected either by a nervous or by an endocrine mechanism).

As we said previously the hypertension may also be the result of stimulation of other vasosensitive zones but in the long run when nephrectomy relieves the high blood pressure any more the disease is probably localized to the brain stem and mechanically incurable.

BIBLIOGRAPHY

AB This list is by no means exhaustive, the reader will find here the publications quoted in the text, and some other ones which may help him if he cannot find the literature we mention

- 1 AJIMOTO, K, *Tr Jap Path Soc* 18 321-324, 1928
- 2 APITZ, K, *Virehow's Arch f path Anat*, 31x 285 431, 1943
- 3 APPELT, H *Ztschr f mikr anat Forsch*, 45 179-197, 1939
- 4 AZOLLA, L, *Compt rend Soc de biol*, 46 336 338, 1891
- 5 AZOLLA, L, *Compt rend Soc de biol*, 47 590-591, 1895
- 6 BARGNANI, W, *Ztschr Zellforsch u mikr Anat*, 26 761-788, 1937
- 7 BARNARD, A, *Developpement et Anatomie du Systeme nerveux du Poumon chez l'Homme et les Vertebres superieurs These de Geneve*, 1 vol 204 pp, Imprimerie du Journal de Geneve, 1940
- 8 BALMANN, A, *Compt rend Soc de phys et d'histoire naturelle de Geneve*, 58 74 78, 1911
- 9 BECHER, H, *Ztschr f aus Mikr u f mikr Techn*, 53 203-214, 1936
- 10 BECHER, H, *Sitzber ges Naturh Marburg*, 71 95-103, 1937
- 11 BECHER, H, *Verhndt der Anat Gesellsch*, in *Anat Anz*, 83 134 137, 1937
- 12 BECHER, H, *Arch Forsch*, 3 351-366, 1949
- 13 BERGER, L, *Arch d'Anat*, 2 255 306, 1923
- 14 BERGER, L, *Bull d'Histol appl*, 9 5 21, 1932
- 15 BERGER, L, *Arch d'Anat micr*, 31 101 109, 1935
- 16 BERGER, L, *Tr Roy Soc Canada (Sect 4, Biol Sc)*, 39 23 27, 1945
- 17 BERKLEY, H J, *J Path & Bact*, 1 406 416, 1893
- 18 BERKLEY, H J, *Bull Johns Hopkins Hosp*, 4 1-3, 1893
- 19 BOEKE, J, *Acta nerv Morphol*, 5 131 179, 1913
- 20 BOEKE, J, *Acta anat*, 8 18 61, 1949
- 21 BOEKE, J, *Ztschr Zellforsch u mikr Anat*, 31 315-363, 1941
- 22 BOEKE, J, *Verhndt des III allrussischen Kongresses der Anatomen, Histologen und Zoologen Leningrad*, 1927 (Quoted by SPILLNER)
- 23 BOEKE, J, *Ztschr f d ges Anat* 27 246 301, 1927
- 24 BOEKE, J, *Arch f Anatforsch*, 3 42 91 1938
- 25 BOEKE, J, *Die arterio-venosen Anastomosen BIRKH edn*, Leipzig, 1939
- 26 BOEKE, J, *Arch f Anatforsch*, 3 42 91 1938
- 27 BOEKE, J, *Arch f Anatforsch*, 3 42 91 1938
- 28 BOEKE, J, *Arch f Anatforsch*, 3 42 91 1938
- 29 BOEKE, J, *Arch f Anatforsch*, 3 42 91 1938
- 30 BOEKE, J, *Arch f Anatforsch*, 3 42 91 1938
- 31 BOEKE, J, *Arch f Anatforsch*, 3 42 91 1938
- 32 BOEKE, J, *Arch f Anatforsch*, 3 42 91 1938
- 33 BOEKE, J, *Arch f Anatforsch*, 3 42 91 1938

76 THE NERVE SUPPLY TO THE KIDNEY

- 34 DANBRIN, L, *Les Nerfs du Rein et de la Capsule d'Enveloppe*, I vol, 328 pp, HENRI CLEDER, Toulouse, 1932
- 35 DE MUYLDER, C, *Compt rend Soc de biol*, 134 114-115, 1940
- 36 DE MUYLDER, C, *Arch biol*, 52 509-521, 1941
- 37 DE MUYLDER, C, *Compt rend Soc de biol*, (Soc belge de biol), 139 189-191, 1945
- 38 DE MUYLDER, C, *Arch biol*, 56 1-70, 1945
- 39 DE MUYLDER, C, *Compt rend Soc de biol* (Soc belge de biol), 140 1112-1114, 1946
- 40 DE MUYLDER, C, *Arch biol*, 59 7-30, 1948
- 41 DE MUYLDER, C, *Arch biol*, 59 7-30, 1948
- 42 DE MUYLDER, C, *Arch biol*, 59 7-30, 1948
- 43 DE MUYLDER, C, *Arch biol*, 59 7-30, 1948
- 44 DES PREZ, J, *Am J Clin Path*, 18 953-960, 1948
- 45 D'ELIANT, T, *Atti d R Accad Med-Chir di Napoli*, 53 9 42, 1899
- 46 DE WINIWARTER, H & SAINTMONT, H, *Arch biol*, 24 1-142, 1909
- 47 DE WINIWARTER, H, *Arch biol*, 25 683-757, 1910
- 48 DE WINIWARTER, H, *Bull d'Histol appl*, 1 1-19, 1924
- 49 DE WINIWARTER, H, *Arch biol*, 54 207-223, 1943
- 50 DINA, M A, BERNASCONI, M & MARTUZZI, M, *Arch ital anat e istol patologica*, 23 51-88, 1950
- 51 DISSE, J, *Märburger Sitzungsberichte*, no 8 november 1898
- 52 DISSE, J, in Prof Dr K VON BARDELEBEN's *Handbuch der Anatomie des Menschen* (Bd 7 I Teil, 85, Harnorgane), G FISCHER, Iena, 1902
- 53 DOUGHERTY T F, *Anat Rec*, 100 105, 1948
- 54 DUNIHUE, F W & CANDON, B H, *Arch Path*, 29 777-784, 1940
- 55 DUNIHUE, F W, *Arch Path*, 32 211-216, 1941
- 56 DUNIHUE, F W, *Anat Rec*, 94 379, 1946
- 57 DUNIHUE, F W, *Anat Rec*, 96 536, 1946
- 58 EDWARDS, J G, *Anat Rec*, 76 381-386, 1940
- 59 EDWARDS, J G, *Anat Rec*, 82 462, 1942
- 60 FLAUT, L, *Compt rend Soc de biol*, 115 1416, 1934
- 61 LIFTMAN, A G, *Am J Anat*, 72 1-27, 1943
- 62 EPSTEIN B & SOTILO, J R, *An Fac med Montevideo*, 31 1039-1054, 1946
- 63 FEYRTER, F, *Ueber diffuse endokrine epitheliale Organe*, BARTH, Leipzig, 1938
- 64 FEYRTER, F, *Virchows Arch f path Anat*, 306 135-174, 1940
- 65 FEYRTER, F, *Wien klin Wchenschr*, 56 42-47, 1943
- 66 FISCHER, H, *Ztschr f mikr-anat Forsch*, 43 342-361, 1938
- 67 FOOT, N C, *Am J Path*, 14 245-252, 1938
- 68 FRANKLIN, K J & Mc LACHLIN, A D, *J Physiol*, 86 386-387, 1936
- 69 FRANKLIN, K J & Mc LACHLIN, A D, *J Physiol*, 88 263-264, 1936
- 70 FRIEDMAN, M & KAPLAN, A, *J Exper Med*, 75 127-134, 1942
- 71 FRIEDMAN, M & KAPLAN, A, *J Exper Med*, 76 307-316, 1942
- 72 FRIEDMAN, M & KAPLAN, A, *J Exper Med*, 77 65-70, 1943
- 73 FRIEDMAN, M & KAPLAN, A, *Proc Soc Exper Biol & Med*, 50 199

BIBLIOGRAPHY

77

- 74 GERARD, P, *Arch biol*, 54 75 92, 1913
 75 GOLDBLATT, H, LYNCH J, HANZAL, R F & SUMNERVILLE W W *J Exper Med* 59 317-379 1934
 76 GOORMAGHTIGH \ *Arch biol*, 43 575 591, 1932
 77 GOORMAGHTIGH \ *Bull Acad roy de méd de Belgique*, 6 380-405 1941
 78 GOORMAGHTIGH \ La Fonction endocrine des Arténoles renales I vol, 110 pp
 PONTÉYV édit Louvain 1944
 79 GOORMAGHTIGH \ *Am J Path* 23 513-529 1947
 80 GRAEF, I & PACE I H *Am J Path*, 16 211 221, 1910
 81 GRAEF J *Am J Path* 16 699 1910
 82 GRAEF J *Am J Path*, 19 121 133 1913
 83 GRAEF J & PROSKAUER G G *Am J Path* 21 779 786 1945
 84 GRAWITZ, P *Vuchows Arch f path Anat* 93 39 63 1883
 85 GRAWITZ P *Arch f Klin Chir* 30 824 834 1884
 86 GRUENWALD P *Inat Rec* 75 237 247 1939
 87 GRUENWALD P *J Morphol* 70 353 387 1942
 88 GRUENWALD P *Inat Rec* 86 321 340 1913
 89 GRUENWALD P *Arch Path* 42 35 48 1916
 90 HAEBLER, *Ztschr f Urol* 26 1922 (Quoted by HRYNIVICHAK)
 91 HANDBURGER J *Physiologie de l'Innervation rénale* I vol 181 pp Masson
 Paris 1936
 92 HARMAN P J & DAVIES H *J Comp Neurol* 89 225 243 1918
 93 HARMAN P J & DAVIES H *Inat Rec* 100 39 1918
 94 HARTMAN F A & BROWNELL K A *The Adrenal Gland* I vol 581 pp I E A
 & LIDICER Philadelphia 1949
 95 HARVEY A J *J Urol* 57 669 692 1947
 96 HERINCA G H & RIVIER J H C *Ztschr f mikr anat Forsch* 34 534 538 1933
 97 HERMAN H & JOURDAN I *Compt rend Soc de biol* 124 1108 1110 1937
 98 HRYNIVICHAK C & BOLCHAERT J J *Bull Acad roy de méd de Belgique* 4 441 455,
 1939
 99 HRYNIVICHAK C *Surgery* 4 487 501 1938
 100 HILBER H *Wilhelm Roux Arch f Entwickl d Organismen* 142 100 120 1912
 101 HIRT A *Ztschr f Anat u Entwickl* 91 581 593 1930
 102 HOELLER 1922 Quoted by DAMBRIN
 103 HOLBROOK M I *Proc Am Soc Micro* 6 51 58 1883
 104 HRYNIVICHAK T *Ztschr f urol Chm* 18 86 110 1942
 105 JANSZ J *J Path & Bact* 54 48, 198 1912
 106 JAWOIN G *Ztschr Zellforsch u mikr Anat* 2 741 767 1925
 107 KANDA K *Mitt d med Gesellsch zu Tokio* 47 693 1933
 108 KAUFMANN J & GOTTIEB R *Am J Physiol* 96 40 44 1931
 109 KAUFMANN W *Proc Soc Exper Biol & Med* 44 227 230 1910
 110 KAUFMANN W *Am J Path* 17 670 1911
 111 KAUFMANN W *Am J Path* 18 783 797 1912
 112 KLEINING F J *Nederl Morphol* 5 237 247 1914
 113 KLEINING I J *Over de Histogenese van den autonomen Zenuwplexus in den*
 Duraal The 1 Groningen 109 pp 1911

THE NERVE SUPPLY TO THE KIDNEY

- 114 KNOCHE, H, *Ztschr f Anat u Entwickl*, 115 97-114, 1950
- 115 v KOLLIKER, A, *Handbuch der Gewebelehre des Menschen*, 4te Aufl, 1863, & 5te Aufl, 1867
- 116 v KOLLIKER, A, *Sitzgsber Physik-Med Ges Wurzburg*, no 2, 17-23, 1893
- 117 KUBO, M, *Mitt med Akad Kioto*, 9 1023-1024, 1933
- 118 KUBO, M & CHOJA, N, *Tr Soc path jap*, 23 923-934, 1933
- 119 KUBO, M, *Mitt med Akad Kioto*, 13 260-262, 1935
- 120 KURE, K, KANDA, K, WAKABAYASHI, A & OKINAKA, S, *Quart J Exper Physiol*, 22 309-321, 1933
- 121 LATARJET, A & BERTRAND, P, *Lyon chirurgical*, 20 452-462, 1923
- 122 LI KOUE-TCHANG, *These de Lyon*, 1923 (Quoted by OKKELS)
- 123 LUDWIG, E, *Acta Anat*, 8 1-17, 1949
- 124 MC MANUS, J F A, *Lancet*, 2 394-396, 1942
- 125 MC MANUS, J F A, *Canad Med Assoc J*, 47 572-578, 1942
- 126 MC MANUS, J F A, *Nature*, 152 417, 1943
- 127 MC MANUS, J F A, *Quart J Micr Science*, 88 39-44, 1947
- 128 MC MANUS, J F A, *Am J Path*, 24 643-653, 1948
- 129 MC MANUS, J F A, *Quart J Micr Science*, 85 97-105, 1949
- 130 MARINESCO, G & GOLDSTEIN, M, *Ann d'anat path*, 10 513-523, 1933
- 131 MASSON, P, *Les Glomus vasculaires*, in *Histophysiologie*, by POLICARD, A, 1 vol, HERMAN & Cie, Paris, 1937
- 132 MASSON, P, *Am J Cancer*, 33 1-32, 1938
- 133 MASSON, P, *Rev canad de biol*, 2 168-243, 1943
- 134 MATHIS, J, *Wien klin Wchnschr*, 47 1444-1449, 1934
- 135 MONSERRAT, J, *Hosp Argent*, 4 637-638, 1934
- 136 MONTALDO, G, *Boll Soc ital Biol sper*, 22 406-407, 1946
- 137 MONTICONE, C, *Med sper, Arch ital*, 6 199-204, 1940
- 138 NAGAI, I, *Arbeit dritt Abt anat Inst kaiserl Univ Kyoto*, 4 52-53, 1935
- 139 NAGEOTTE, J, *L'organisation de la Matiere dans ses rapports avec la Vie* 1 vol, ALCAN, Paris, 1922
- 140 NELSON, A, *Am J Path*, 14 831-842, 1938
- 141 NEUMANN, K, *Ztschr Zellforsch u mikr Anat*, 34 520-546, 1949
- 142 NIEBERLE, *Lurchows Arch f path Anat*, 247 599-603, 1923
- 143 NONIDEZ, J, *Am J Anat*, 61 203-231, 1937
- 144 NONIDEZ, J, *Am J Anat*, 65 361-413, 1939
- 145 NONIDEZ, J, *Am J Anat*, 68 151-189, 1941
- 146 NONIDEZ, J & HARE, K, *J Comp Neurol*, 76 91-118, 1942
- 147 OBERLING, C, *Compt rend Acad Sc*, 184 1200-1202, 1927
- 148 OBERLING, C, *Am J Path*, 20 155-171, 1944
- 149 OBERLING, C, *Rev Assoc med argent*, 58 12-14, 1944
- 150 O'CROWLEY, G R & RUSH, T W, *J Urol*, 50 756-768, 1943
- 151 OKKELS, H, *Bull d'histol appl*, 6 12-33, 1929
- 152 OKKELS, H, *Bull d'histol appl*, 6 113-118, 1929
- 153 OLIVER, J & LUEY, A S, *Arch of Path*, 18 777-816, 1934
- 154 OLIVER, J, *J Urol*, 63 373-403, 1950
- 155 PAPPENHEIM, S, *Muller's Arch*, 534-537, 1841

156. PENSÉ, A, *Boll Soc med chir de Paris*, 234-245, 1896
157. PETER, K., *Verhandl anat. Gesellsch. Würzburg*, in *Anat Anz* (Erganz. Heft), 30 114-124, 1907
158. PETER, K., *Untersuchungen über Bau und Entwicklung der Niere* Heft 1 G FISCHER, Leipzig, 1909
159. PICK, L., *Med Klin*, no 1 3-6, 1927
160. PIRNER, F., *Anat Anz*, 97 45-53, 1949
161. RANSON, S W & BILLINGSLEY, P R, *J Comp Neurol*, 29 313-358, 1918
162. REILLY, J., COMPAGNON, A., LAPORTE, A & DU BUIT, H., *Le rôle du système nerveux en Pathologie rénale* 1 vol, 112 pp., MASSON, Paris, 1942
163. RENVER, O., *Die Innervation der Niere*, in L R MÜLLER's *Lebennerven und Lebensstriche* 1 vol, J SPRINGER, Berlin, 1931
164. RETZIUS, G., *Biol Untersuchungen*, 3 53 56, 1892
165. RIOPELLE, J L., *Rec canad de biol*, 4 40-65, 1945
166. RIOPELLE, J L., *Rec canad de biol*, 4 66-103, 1945
167. RUYTER, J H C., *Ztschr Zellforsch u mikr Anat*, 2 242-248, 1925
168. SCHILLER, W., *Am J Path*, 27 622-623, 1941
169. SCHILLER, W., *Arch of Path*, 33 879-901, 1942
170. SCHLOSS, G., *Histet Med Acta*, 12 777-800, 1945
171. SCHLOSS, G., *Acta Anat*, 1 365-410, 1946
172. SCHLOSS, G., *Histet Med Acta*, 14 22-41, 1947
173. SCHLOSS, G., *Acta Anat*, 6 80 91, 1948
174. SCHUMACHER, S., *Ztschr f mikr-anat Forsch*, 42 107-130, 1948
175. SELYE, H & STONE, H., *J Urol*, 56 399-419, 1946.
176. SELYE, H & STONE, H., *Anat Rec*, 97 368, 1947
177. SELYE, H., *Nature*, 158 131, 1946
178. & SWIRNOW, A F., *Anat Anz*, 19 347 359 1901
179. SPANNER, R., *Verhandl anat. Gesellsch.* 37, in *Anat Anz*, (Erganz. Heft), 66 88 98, 1928
180. SPANNER, R., *Verhandl anat. Gesellsch.* 45, in *Anat Anz*, (Erganz. Heft), 85 81 90, 1937
181. STÖHR, P., in von MOLLFELDORFF's *Handbuch der mikroskopischen Anatomie des Menschen*, Bd 4, 1 Teil, J SPRINGER, Berlin, 1928
182. STONE, L S., *J Exper Zool*, 35 421 496, 1922
183. STONE, L S., *Wilhelm Roux' Arch f Entwicklungsmechanik d Organismen*, 118 40-77, 1929
184. SZABO, I., *Acta Urol* (Budapest), 2 31 41, 1918
185. SZANTROCH, Z., *Arch d Anat, d Histol et d Embryol*, 25 305 328, 1938
186. THORSSEN, G., *Nordisk Med*, 34 1391-1393, 1947
187. TRILETA, J BARCIA, A F., DANIEL, P M & FRANKLIN, K J & PRICHARD, M M L., *Studies of the renal circulation* 1 vol 187pp BLACKWELL Scientific publications Oxford, 1947
188. TRILETA, J., *Glasgow Med Jour* 31 217 242, 1950
189. LAGEWITZER, L., *Stain technol*, 18 183 186 & 187 188, 1943
190. VAN CAMPENHOUT, E., *Quart Res Biol*, 5 23 50 & 217 231, 1930
191. VAN CAMPENHOUT, L., *Arch de biol*, 42 479 507, 1931

- 192 VAN CAMPENHOUT, E, *Arch de biol*, 48 611-666, 1937
- 193 VAN CAMPENHOUT, E, *Bull Acad roy de med de Belgique*, 10 256-273, 1945
- 194 VAN CAMPENHOUT, E & DE MUYLDER, C, *Arch de biol*, 57 1-11, 1946
- 195 VAN CAMPENHOUT, E, *Acta Anat*, 4 73-78, 1947
- 196 VAN CAMPENHOUT, F, *Compt rend de l'Assoc des Anat in Bull de l'Assoc des Anat*, no 50 1-6, 1947
- 197 VAN CAMPENHOUT, E & WITSCHI, E, *J Clin Endocrinol* 8 271-274, 1948
- 198 VAN CAMPENHOUT, E, *Rev Canad de biol*, 8 374-429, 1949
- 199 VAN GEELTRUYDEN, J, *Arch de biol* 57 145-181, 1946
- 200 VAN GERUGHTEN, A, *Verhandl der anat Gesellschaft*, 1892 (Quoted in textbook, 1897)
- 201 VAN GERUGHTEN, A, *Anatomie du Système nerveux de l'Homme* I vol, 941 pp, 2e edit, UYSTPRUYST-DIEUDONNE, Louvain, 1897
- 202 VAN GELDEREN, C, *Helvet Chir Acta*, 16 423-431, 1949
- 203 VAN GELDEREN, C, *Bull de l'Assoc des Anat*, no 50 1-6, 1947
- 204 VAN GELDEREN, C, *Bull de l'Assoc des Anat*, no 50 1-6, 1947
- 205 VAN GELDEREN, C, *Bull de l'Assoc des Anat*, no 50 1-6, 1947
- 206 VAN GELDEREN, C, *Bull de l'Assoc des Anat*, no 50 1-6, 1947
- 207 WRETE, M, *Stain technol*, 25 149-152, 1950
- 208 YOUNG, *1-5, 1936*
- 209 YOUNG
- 210 YOUNG
- 211 ZIMMERMANN, K W, *Ztschr f mikr-anat Forsch*, 18 520-552, 1929
- 212 ZIMMERMANN, K W, *Ztschr f mikr-anat Forsch*, 32 176-277, 1933

